

**UNIVERSIDADE FEDERAL DE CAMPINA GRANDE  
CENTRO DE SAÚDE E TECNOLOGIA RURAL  
CAMPUS DE PATOS - PB  
PROGRAMA DE PÓS-GRADUAÇÃO EM MEDICINA VETERINÁRIA**

**PLANTAS HEPATOTÓXICAS DA PARAÍBA: 1. FIBROSE HEPÁTICA PERIACINAR CAUSADA POR *Tephrosia cinerea* EM OVINOS; 2. INTOXICAÇÃO ESPONTÂNEA AGUDA EM OVINOS POR *Crotalaria retusa* E CONTROLE BIOLÓGICO DA PLANTA.**

**Kézia dos Santos Carvalho**

Patos / PB

2009

# **Livros Grátis**

<http://www.livrosgratis.com.br>

Milhares de livros grátis para download.



Universidade Federal  
de Campina Grande

**CENTRO DE SAÚDE E TECNOLOGIA RURAL  
CAMPUS DE PATOS - PB  
PROGRAMA DE PÓS-GRADUAÇÃO EM MEDICINA VETERINÁRIA EM RUMINANTES  
E EQUIDEOS**

**PLANTAS HEPATOTÓXICAS DA PARAÍBA: 1. FIBROSE HEPÁTICA PERIACINAR  
CAUSADA POR *Tephrosia cinerea* EM OVINOS; 2. INTOXICAÇÃO ESPONTÂNEA  
AGUDA EM OVINOS POR *Crotalaria retusa* E CONTROLE BIOLÓGICO DA PLANTA.**

Trabalho apresentado ao Curso de Pós-Graduação em Medicina Veterinária, UFCG, Centro de Saúde e Tecnologia Rural, Campus de Patos – PB. Como requisito para obtenção do Título de Mestre em Medicina Veterinária em Ruminantes e Equideos.

Orientador: Dr. Franklin Riet - Correa.

Mestranda: Kézia dos Santos Carvalho.

Patos /PB  
2009

## SUMÁRIO

	Pág.
Lista de Figuras .....	3
Lista de Tabelas .....	3
1 Introdução .....	4
1.1 Referências .....	5
2 CAPÍTULO I: Fibrose Hepática Periacinar causada por <i>Tephrosia cinerea</i> em ovinos.....	8
2.1 Resumo .....	9
3 CAPÍTULO II: Intoxicação espontânea aguda por <i>Crotalaria retusa</i> em ovinos e controle da planta com ovinos.....	21
3.1 Resumo .....	21
4 Conclusão: .....	27
5 Anexo I Periacinar Liver Fibrosis caused by <i>Tephrosia cinerea</i> in sheep.....	29
6 Anexo II Author Instructions – Veterinary Pathology .....	39
7 Anexo III Spontaneous acute poisoning by <i>Crotalaria retusa</i> in sheep and biological control of the plant with sheep.	50
8 Anexo IV Guide for Authors – Toxicon.....	57

**Capítulo I.-Fibrose Hepática Periacinar causada por *Tephrosia cinerea* em ovinos. **Pag.****

Figura 1	Valores sorológicos médios de proteínas totais dos grupos experimental e controle antes da administração da planta e durante o experimento.....	11
Figura 2	Valores sorológicos médios de albumina dos grupos experimental e controle antes da administração da planta e durante o experimento.....	11
Figura 3	Valores médios sorológicos de AST dos grupos experimental e controle antes da administração da planta e durante o experimento.	12
Figura 4	Valores médios sorológicos de GGT dos grupos experimental e controle antes da administração da planta e durante o experimento.	12
Figura 5	Fígado com superfície capsular difusamente nodular e irregular com áreas escurecidas. ....	13
Figura 6	Fibrose periacinar, formando pontes interlobulares.....	14
Figura 7	Neovasos sanguíneos são observados na área de fibrose periacinar.	14
Figura 8	Fibrose com espessamento da cápsula de Glisson com proliferação para o parênquima.....	14
Figura 9	Moderada proliferação de células epiteliais de ductos biliares e leve fibrose.....	14
Figura 10	Capilar sinusoidal com células acentuadamente tumefeitas obstruindo a luz do capilar.....	
Figura 11	Hepatócito com acentuada hiperplasia do retículo endoplasmático liso. Algumas fibras colágenas aparecem entre hepatócitos (setas).....	15

**CAPITULO II - Intoxicação espontânea aguda por *Crotalaria retusa* em ovinos e controle da planta com ovinos.**

Figura 1	<i>C. retusa</i> em brotação apresentando folhas jovens consumidas e galhos com partes secas.....	24
----------	---	----

**Lista de Tabelas**

**CAPITULO II - Intoxicação espontânea aguda por *Crotalaria retusa* em ovinos e controle da planta com ovinos**

Tabela 1.	Bioquímica sanguínea de seis ovinos intoxicados espontaneamente por <i>C. retusa</i> .....	22
-----------	--	----

## Introdução

As plantas hepatotóxicas, podem ser classificadas de acordo com a ação patológica em plantas que causam fibrose hepática, plantas que causam necrose e plantas que provocam fotossensibilização secundária (Riet-Correa & Mendez 2007). No semi-árido nordestino as plantas que causam fibrose hepática são *Crotalaria retusa* (Nobre et al. 2005) e *Tephrosia cinerea* (Santos et al. 2007, Silva et al. 2006). Diferentes espécies de *Brachiaria*, incluindo *B. decumbens*, *B. brizantha* e *B. humidicola* causam fotossensibilização secundária (Riet-Correa & Mendez 2007) e *Crotalaria retusa* e *Cestrum laevigatum* causam necrose centrolobular. Em bovinos *C. retusa* pode também causar fotossensibilização (Santos et al 2008).

Na região semi-árida da Paraíba a intoxicação por *Crotalaria retusa* ocorre em equínos, bovinos e ovinos nas formas aguda e crônica, causando necrose centrolobular e fibrose hepática (Nobre et al 2004). Em ovinos a forma aguda ocorre quando ingerem sementes durante a época seca ou quando há escassez de forragem (Nobre et al. 2005, Dantas et al. 2004) .

*Tephrosia cinerea* caracteriza-se por sua resistência à seca e capacidade de se manter verde durante a maior parte do ano, sendo uma planta muito comum na região do semi-árido nordestino. É uma importante invasora que se torna dominante em áreas onde o solo apresenta pouca cobertura vegetal como resultado de práticas agrícolas erradas. Esta planta causa uma doença conhecida como barriga de água e afeta principalmente ovinos (Santos et al. 2007).

Este trabalho tem como objetivo descrever estudos realizados com *Tephrosia cinerea* e *Crotalaria retusa* em ovinos. Um trabalho refere-se à reprodução experimental da intoxicação por *Tephrosia cinerea* em ovinos; e o segundo trabalho relata um surto de intoxicação espontânea aguda em ovinos por *Crotalaria retusa* no município de Serra Negra do Norte, Rio Grande do Norte e o controle biológico de pastagem infestada por esta planta com ovinos.

## Referências

1. Dantas, A. F. M., Nobre, V. M. T., Riet-Correa F., Tabosa, I. M., Junior, G. S., Medeiros, J. M.; Silva, R. M. N.; Silva, E. M. N.; Anjos, B. L. & Medeiros, J. K. D., 2004. Intoxicação crônica espontânea por *Crotalaria retusa* (Fabaceae) em ovinos na região do semi-árido paraibano, Brasil. *Pesq. Vet. Bras.* 24 (supl.), 18-19.
2. Nobre, V. M. T., Dantas, A. F. M., Riet-Correa, F., Barbosa, Filho. J. M., Tabosa, I. M., Vasconcelos, J. S. V. 2005. Acute intoxication by *Crotalaria retusa* in sheep. *Toxicon* 45, 347-352.
3. Riet-Correa, F., Méndez, M. C., 2007. Plantas Hepatotóxicas, In: Riet-Correa, F., Schild A. L., Méndez, M. D. C., Lemos, R. A. A., Doenças de ruminantes e eqüinos, vol. 2. Santa Maria, pp. 99-125.
4. Santos, J.C.A, Riet-Correa, F., Dantas, A. F. M., Barros, S. S., Molyneux, R. J., Medeiros R.M.T., Silva, D.M. & Oliveira O.F., 2007. Toxic hepatopathy in sheep associated with the ingestion of the legume *Tephrosia cinerea*. *J. Vet. Diag. Invest.* 19,690-694.
5. Santos, J. C. A., Riet-Correa, F., Simões, S V. D., Barros, C.S.L., Patogênese, sinais clínicos e patologia das doenças causadas por plantas hepatotóxicas em ruminantes e eqüinos do Brasil. *Pes. Vet. Bras.* 28 (1), 1-14.
6. Silva, D. M.; Riet-Correa F.; Medeiros, R. M. T.; Oliveira, O. F. 2006. Plantas tóxicas para ruminantes e eqüídeos no Seridó Ocidental e Oriental do Rio Grande do Norte. *Pesq. Vet. Bras.* 26(4), 223-236, out /dez.

## CAPITULO I

Fibrose hepática periacinar causada por *Tephrosia cinerea* em ovinos



Tradução do trabalho a ser enviado para publicação na revista  
Veterinary Pathology como brief communication. (anexo I)

Fibrose hepática periacinar causada por *Tephrosia cinerea* em ovinos

K. S. CARVALHO, R. M. T. MEDEIROS, A. F. M. DANTAS, J. C. A. SANTOS, S. S. Barros,  
F. RIET-CORREA

Titulo curto: Fibrose hepática por *T. cinerea* em ovinos

Autor para Correspondência: Franklin Riet-Correa, Laboratório de Patologia veterinária, Centro de Saúde e Tecnologia Rural, Universidade Federal de Campina Grande, Hospital Veterinário, Patos, Avenida Universitária,S/N, Bairro Santa Cecília, Patos, PB, 58708-110, Brasil.

E-mail: [franklin.riet@pq.cnpq.br](mailto:franklin.riet@pq.cnpq.br). Fone: 55-83-34239735, fax: 55-83-34233231.

## Fibrose hepática periacinar causada por *Tephrosia cinerea* em ovinos

K S CARVALHO, R M T MEDEIROS, A F M DANTAS, J C A SANTOS, S. S. Barros, F  
RIET-CORREA

Hospital Veterinário Universidade Federal de Campina Grande, Patos 58708-110, PB, Brasil (KSC, RMTM, AFMD, JCAS, FRC), Laboratório Regional de Diagnóstico, Universidade Federal de Pelotas, Pelotas, 96010-900, Brasil (SSB).

**Resumo** - *Tephrosia cinerea* tem sido associada com ascite e fibrose hepática em ovinos. A planta foi administrada *ad libitum*, por 60-80 dias, a três ovinos. Outros três ovinos foram utilizados como controle. Todos os ovinos tratados tiveram hipoproteïnemia e aumento das atividades de  $\gamma$ -glutamyltransferase e aspartato aminotransferase, após uma semana de ingestão da planta. Progressiva perda de peso, desidratação, anorexia e ascite foram observadas após 45-60 dias de consumo da planta. Na necropsia havia presença de líquido nas cavidades torácica, abdominal e pericárdica e o fígado estava esbranquiçado, com superfície nodular e consistência firme. Ao exame histológico, a principal lesão do fígado foi fibrose periacinar e subcapsular associada à hemorragia e necrose. A microscopia eletrônica do fígado evidenciou tumefação das células endoteliais, hiperplasia do retículo endoplasmático em hepatócitos, e fibras colágenas entre os hepatócitos e no espaço de Disse. A doença é semelhante à intoxicação por *Galenia africana* em ovinos e à doença veno-oclusiva.

Palavras-chave: Ascite, fibrose hepática periacinar, doença veno-oclusiva, plantas hepatotóxicas, hipertensão portal.

*Tephrosia cinerea* da família Leguminosae, está associado a uma doença caracterizada por ascite e fibrose hepática progressiva em ovinos, no semi-árido brasileiro, nos estados do Rio Grande do Norte, Ceará<sup>4,6</sup> e Paraíba (Carvalho 2008, dados não publicados), Nordeste do Brasil. A doença ocorre durante a estação seca em áreas severamente invadidas por *T. cinerea* e ovinos

apresentam sinais clínicos de intoxicação depois de algumas semanas ou meses de consumo da planta. A morbidade varia entre 10% e 70% e a letalidade é de aproximadamente 50%. Se o rebanho é transferido, no início dos sinais clínicos, para outras áreas sem a planta, a maioria dos ovinos afetados se recuperam e novos casos não são observados. A intoxicação foi reproduzida experimentalmente em 2 ovinos: um que tinha se recuperado espontaneamente da doença e que ingeriu a planta durante 40 dias, e outro criado em uma área livre de *T. cinerea* e ingeriu a planta por 230 dias.<sup>4</sup> Este ovino apresentou lesões características de amiloidose no fígado e rim.<sup>4</sup> O objetivo deste trabalho foi demonstrar que *T. cinerea* é a causa da doença e estudar a patologia da intoxicação.

Seis ovinos mestiços de Santa Inês, machos, com 3-5 meses de idade, pesando 14-17 kg, criados em uma área sem *T. cinerea* foram utilizados no experimento. Partes aéreas de *T. cinerea*, em fase de sementação, foram coletadas em uma fazenda onde ocorreu a doença, no município de Caicó, Rio Grande do Norte, durante fevereiro e março de 2007. A planta foi secada à sombra por sete dias e armazenada em sacos plásticos. Os três ovinos experimentais receberam feno da planta diariamente, *ad libitum*, e os outros três ovinos foram utilizados como controle e recebiam feno de *Cynodon dactylon* (capim tifton). Todos os ovinos receberam também 1% do peso vivo de ração comercial para ovinos e água *ad libitum*. Durante o experimento, os animais foram alojados em baias individuais e, diariamente, examinados clinicamente. Os ovinos 1, 2 e 3 apresentaram os primeiros sinais clínicos de intoxicação 45, 60 e 50 dias após o início da ingestão, respectivamente. Todos tiveram perda progressiva de peso, apatia, pêlos secos e sem brilho, perda de apetite e desidratação moderada. Os Ovinos 1 e 2 tiveram distensão abdominal bilateral. Líquido amarelo translúcido foi obtido na paracentese abdominal nos três ovinos. O sangue foi coletado no início do experimento e a cada 6-9 dias após o início da ingestão. Atividades de  $\gamma$ -glutamyltransferase (GGT), aspartato aminotransferase (AST) e concentrações de proteína total foram determinadas utilizando método padrão.<sup>5</sup> Na análise bioquímica foi observado hipoproteinemia (Fig. 1), hipoalbumemia (Fig.2) e aumento das atividades de AST (Fig.3) e GGT (Fig.4).

Fig.1: Valores sorológicos médios de proteínas totais dos grupos experimental e controle antes da administração da planta e durante o experimento.

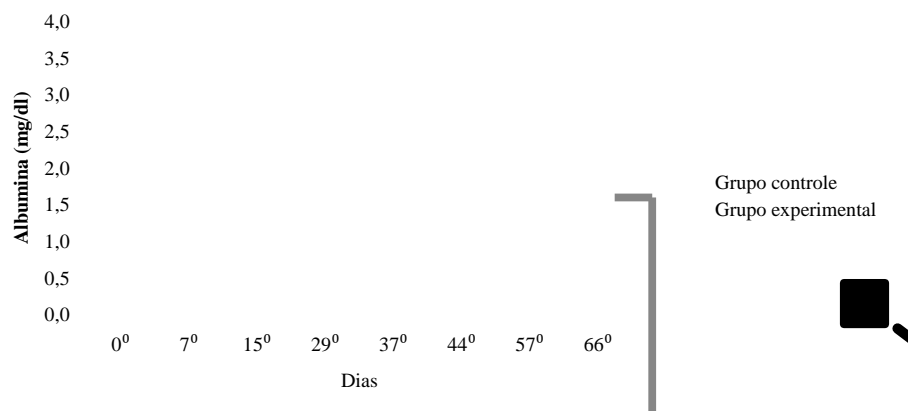

Fig. 2: Valores sorológicos médios de albumina dos grupos experimental e controle antes da administração da planta e durante o experimento..

Fig.3: Valores médios sorológicos de AST dos grupos experimental e controle antes da administração da planta e durante o experimento.

Fig.4 Valores médios sorológicos de GGT dos grupos experimental e controle antes da administração da planta e durante o experimento.

O ovino 1 foi eutanasiado após dez dias do início dos sinais clínicos e os ovinos 2 e 3, 20 dias após os primeiros sinais. Na necropsia do Ovino 1 observou-se dois litros de líquido translúcido na cavidade abdominal. O fígado apresentava filamentos de fibrina com superfície capsular difusamente nodular e irregular com áreas escurecidas (Fig. 5). Ao corte estava firme

com áreas esbranquiçadas interpostas por áreas avermelhadas. O mesentério apresentava-se gelatinoso e espessado por líquido de edema e também se observavam anastomoses porto-sistêmicas. Os linfonodos mesentéricos e outros linfonodos da cavidade abdominal estavam edemaciados. Dilatação dos vasos linfáticos foram observadas na parede da vesícula biliar. Havia ainda, no saco pericárdico, aproximadamente 10-20 ml de líquido transparente amarelado. Os demais ovinos apresentaram lesões semelhantes, sendo que o ovino 2 tinha 1,7 L de líquido abdominal, além de 75 ml líquido na cavidade torácica e 15-20 ml dentro do saco pericárdico e o ovino 3 apresentava pouco líquido abdominal (170 ml) e discreto hidropericárdio.



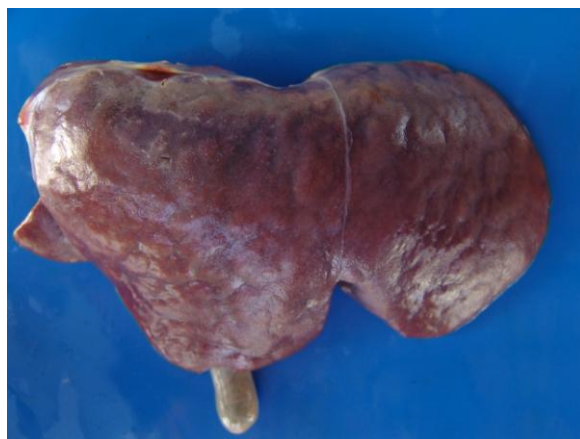

Fig. 5: Fígado com superfície capsular difusamente nodular e irregular com áreas escurecidas.

Amostra de órgãos das cavidades torácica e abdominal e do sistema nervoso central foram fixados em formol tamponado a 10% e processados rotineiramente para avaliação histológica e corados pela hematoxilina e eosina (HE). Seções histológicas do fígado foram selecionadas e coradas com o tricrômico de Masson para tecido conjuntivo. Ao exame histológico do fígado dos três animais experimentais observou-se fibrose periácinar, formando, freqüentemente, pontes interlobulares (Fig.6). A fibrose era mais acentuada no Ovino 1 do que nos Ovinos 2 e 3. Nas áreas de fibrose observavam-se, freqüentemente, duas ou mais veias periacinares (Fig.7). Em algumas áreas havia discreta fibrose entre os cordões de hepatócitos e desorganização estrutural do padrão histológico. Na região periácinar, associada às áreas de fibrose, observavam-se necrose e hemorragias. Ocasionalmente, áreas de necrose e hemorragias se juntavam a áreas de

necrose dos lóbulos adjacentes. Observou-se fibrose com espessamento da cápsula de Glisson e proliferação para o parênquima da região subcapsular (Fig. 8). Ocasionalmente o tecido fibroso circundava grupos de hepatócitos que ficavam isolados. Hepatócitos do parênquima subcapsular estavam severamente vacuolizados. Discreta vacuolização e necrose individual de hepatócitos foram observadas na zona periportal e mediozonal. Moderada proliferação de células epiteliais dos ductos biliares e leve fibrose periportal também foram observados. ( Fig.9).

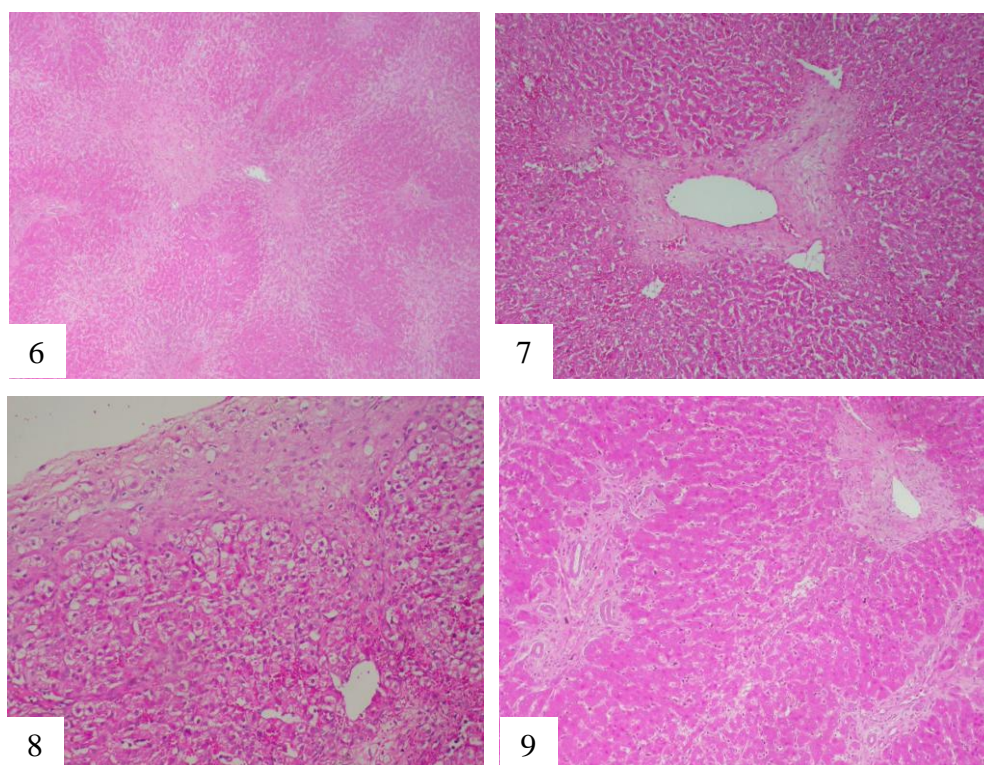

Fig. 5: A-Fibrose periacinar, formando pontes interlobulares. Fig. 7: Neovasos sanguíneos são observados na área de fibrose periacinar. Fig 8: Fibrose com espessamento da cápsula de Glisson com proliferação para o parênquima. Fig 9: Moderada proliferação de células epiteliais de ductos biliares e leve fibrose

Nos Ovinos 1 e 3, fragmentos do fígado foram colhidos imediatamente após a eutanásia e fixados em glutaraldeído a 2% com 2% de paraformaldeído, em 0,4 M de solução tampão de cacodilato de sódio (pH 7,4), pós-fixadas em tetróxido ósmio a 1%, tamponado em cacodilato de sódio a 0,4 M (pH 7,4 ), e embebidos em Epon 812. Cortes finos foram corados com azul de metileno. Cortes ultrafinos foram corados com citrato de chumbo e acetato de uranila e



examinados com um microscópio eletrônico de transmissão Zeiss EM109 80 kV. No exame ultra-estrutural, foi observado, em ambos ovinos, acentuada tumefação das células endoteliais dos sinusoides obstruindo o lúmen sinusoidal (Fig.10), com eritrodiapedese para o espaço de Disse. Os hepatócitos estavam degenerados ou necróticos com hiperplasia do retículo endoplasmático liso associado à grânulos de glicogênio. Proliferação de fibras colágenas estava presente entre os hepatócitos e no espaço de Disse (Fig.11). No Ovino 3, imagens negativas de cristais foram observadas dentro do retículo endoplasmático liso dilatado.

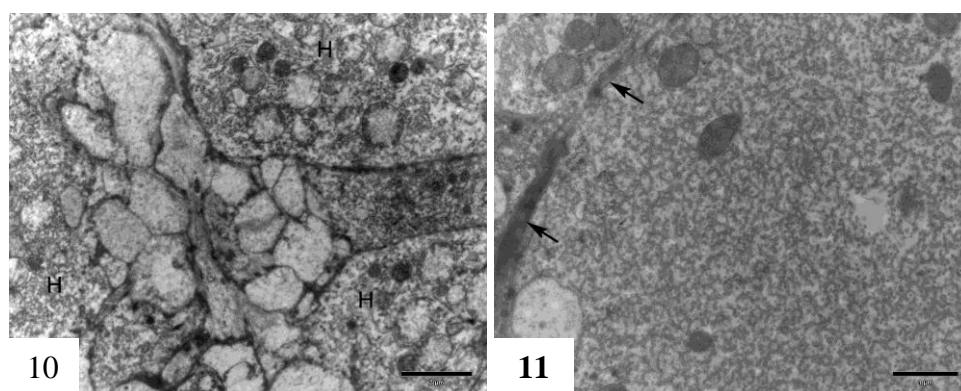

Fig. 10: Capilar sinusoidal com células acentuadamente tumefeitas obstruindo a luz do capilar. Hepatócitos (H). Fig. 11: Hepatócito com acentuada hiperplasia do retículo endoplasmático liso. Algumas fibras colágenas aparecem entre hepatócitos (setas).

Os resultados deste estudo demonstram que a doença é causada pela ingestão de *Tephrosia cinerea* como proposto por Santos et al.<sup>4</sup> No entanto, os sinais clínicos neste experimento começaram 45-60 dias após o início da administração, enquanto que no experimento anterior<sup>4</sup>, ocorreram depois de 200 dias de consumo da planta em um ovino que consumiu apenas as sementes da planta durante os primeiros 143 dias e, posteriormente, feno de toda a planta. Estes resultados sugerem que as sementes não são tóxicas e que a intoxicação só ocorre pela ingestão da parte aérea da planta.

A principal lesão histológica encontrada neste experimento foi fibrose periportal associada com necrose e hemorragia. Nos estudos iniciais realizados por Santos et al.<sup>4</sup>, as principais lesões histológicas encontradas foram relatadas como fibrose periportal. A histologia do fígado dos casos espontâneos e experimentais estudados por Santos et al.<sup>4</sup> foram revisados e

todos tinham fibrose periacinar, confirmando que esta é a principal lesão de intoxicação por essa planta. Santos et al<sup>4</sup>, também relataram amiloidose do fígado e de outros órgãos em um caso experimental, sugerindo que esta lesão foi devida à linfadenite caseosa. A ausência de amiloidose nos três ovinos deste experimento confirma que a planta não causa amiloidose.

Nos casos estudados neste trabalho e em casos experimentais relatados por Santos et al.<sup>4</sup> a fibrose está associada com hemorragia e necrose, porém, em casos espontâneos a fibrose pode ou não estar associados com hemorragia e necrose.<sup>4</sup> Moderada fibrose, com ausência de hemorragia e necrose, foi observada em dois animais eutanasiados poucas semanas depois de serem retirados das pastagens invadidas por *T. cinerea* (Santos et al. 2007, dados não publicados). Estas observações sugerem que as lesões, incluindo a fibrose, são reversíveis e estão em concordância com informações relatadas por proprietários de que animais com sinais clínicos podem se recuperar.

Os sinais clínicos e lesões da intoxicação por *T. cinerea* são semelhantes aos relatados na intoxicação por *Galenia africana* em ovinos e caprinos no sul da África.<sup>3,8</sup> Em ambas, as plantas, a lesão primária é a fibrose periacinar hepática mas, na intoxicação por *G. africana* animais com sinais clínicos avançados podem desenvolver hipertrofia miocárdica de miócitos, com subsequente degeneração, necrose e fibrose.<sup>8</sup> Estas lesões cardíacas não foram encontradas na intoxicação por *T. cinerea*, mas poderão ocorrer nos casos mais avançados, uma vez que, de acordo com Van Der Lugt et al<sup>8</sup>, afetam os animais com período de manifestação clínica mais longo e são secundárias à lesão hepática.

A fibrose periacinar é a principal lesão observada na doença veno-oclusiva (VOD), que é comum em humanos, bovinos e cães intoxicados por alcalóides pirrolizidínicos (APs).<sup>7</sup> Na VOD a lesão primária ocorre no endotélio dos sinusóides, e é seguida por extravasamento de eritrócitos, depósitos de fibrina, necrose de hepatócitos e subsequente fibrose periacinar.<sup>2,7</sup> Na intoxicação por *T. cinerea*, a acentuada dilatação das células endoteliais dos sinusóides, associada com extravasamento de hemácias e alterações degenerativas e necrose de hepatócitos observados na microscopia eletrônica, sugerem que o mecanismo de dano hepático nesta intoxicação é semelhante ao sugerido para a VOD. APs não foram encontrados em *T. cinerea*.<sup>4</sup>

A acentuada fibrose subcapsular com projeções para o parênquima hepático é a principal causa do aparecimento de nódulos na superfície do fígado. A fibrose periacinar aumenta a

resistência do fluxo portal intra-hepático pós-sinusoidal causando aumento da pressão hidrostática<sup>6</sup>, que provavelmente, associado à hipoproteinemia, é a principal causa de ascite na intoxicação por *T. cinerea*. A hipertensão portal também induz angiogênese (neovascularização) na região periacinar e anastomoses porto-sistêmicas. Aumento das atividades séricas da GGT e AST foram observados no exame realizado 7 dias após a administração, atingindo o máximo de atividade em 16 e 39 dias, respectivamente, sugerindo que essas enzimas podem ser utilizadas para a identificação precoce dos animais afetados. No semi-árido, a intoxicação por *T. cinerea* deve ser diferenciada da intoxicação crônica por *Crotalaria retusa* em ovinos, que também causa fibrose hepática e ascite, mas também causa encefalopatia hepática e megalocitose.<sup>1</sup> No entanto, para o diagnóstico definitivo é necessário inspecionar a área onde os ovinos estão pastando para observar a presença de *T. cinerea* ou *C. retusa*.

**Agradecimentos.-** Este projeto foi financiado pelo programa Institutos do Milênio (Proc. 420012/2005-2) e pelo Programa de Apoio a Núcleos de Excelência (PRONEX), grant N° 001/04, CNPq, FAPESQ, MCT.

## Referencias

1. Dantas AFM, Nobre VMT, Riet-Correa F, Tabosa IM, Junior GS, Medeiros JM, Silva RMN, Silva EMN, Anjos BL & Medeiros JKD: Intoxicação crônica espontânea por *Crotalaria retusa* (Fabaceae) em ovinos na região do semi-árido paraibano, Brasil. *Pesq. Vet. Bras.* 24 (supl.): 18-19, 2004.
2. Deleve L D, Shulman H M, Mcdonald G B: *Seminars in liver disease*.vol.22, n1, p.27-41, 2002.
3. Kellerman TS, Coetzer JAW, Naudé TW, Botha CJ: *Plant poisonings and mycotoxicoses of livestock in Southern Africa*. Oxford University Press, Capetwon, p 21-52, 2005.
4. Santos JCA, Riet-Correa F, Dantas AFM, Barros SS, Molyneux RJ, Medeiros RMT, Silva DM & Oliveira OF: Toxic hepatopathy in sheep associated with the ingestion of the legume *Tephrosia cinerea*. *J. Vet. Diag. Invest.* **19**:690-694, 2007.
5. Shimid M, Von Forstner. In: *Laboratory testing in veterinary medicine. Diagnosis and monitoring*. Boehringer Mannheim, Manheim, Germany, p 77-92, 1986.

6. Silva DMF, Riet-Correa, Medeiros RMT, Oliveira OF: Plantas tóxicas para ruminantes e eqüídeos no Seridó Ocidental e Oriental do Rio Grande do Norte. *Pesquisa Veterinária Brasileira*. **26**(4): 223-236, out./dez, 2006.
7. Stalker M J, Hayes MA: Liver and biliar system. In: Jubb, Kennedy and Palmer's Pathology of domestic animals, ed. Maxie MG, v 2, pp297-388, 5<sup>th</sup> ed, Academic Press, San Diego, 2007.
8. Van der Lugt JJ, Schultz RA, Fourie N, Hon LJ, Jordaan P. & Labuschagne L: *Galenia africana* L. poisoning in sheep and goats: hepatic and cardiac changes. *Onderstepoort J. Vet. Res.* **59**(4):323-333, 1992.

## **CAPITULO II**

Intoxicação espontânea aguda por *Crotalaria retusa* em ovinos e controle da planta com ovinos

Tradução do trabalho a ser enviado para publicação na revista Toxicon (Anexo II) como Short communication.

## **Intoxicação espontânea aguda por *Crotalaria retusa* em ovinos e controle da planta com ovinos**

K. S. Carvalho<sup>a</sup>, A. F. M. Dantas<sup>a</sup>, Rosane M. T. Medeiros<sup>a</sup>, F. Riet-Correa<sup>a1</sup>

<sup>a</sup> Laboratório de Patologia veterinária, Centro de Saúde e Tecnologia Rural, Universidade Federal de Campina Grande, Hospital Veterinário, Patos, Avenida Universitária,S/N, Bairro Santa Cecília, Patos, PB, 58708-110, Brasil.

### **Resumo**

Após o diagnóstico de intoxicação aguda por *Crotalaria retusa*, 21 ovinos adultos do rebanho afetado retornaram ao pasto para consumir a planta que estava em brotação. Devido ao contínuo consumo da planta a mesma foi secando progressivamente. Os ovinos não apresentaram sinais clínicos nem alterações bioquímicas e pariram cordeiros saudáveis durante o período experimental. Os resultados obtidos neste experimento demonstram que ovinos podem ser usados para controle biológico de *C. retusa*.

Palavras chave: *Crotalaria retusa*, ovinos,intoxicação aguda,controle biológico.

A intoxicação aguda por *Crotalaria retusa* em ovinos (Nobre et al. 2005) e a intoxicação crônica em ovinos (Dantas *et al.* 2004), bovinos (Nobre *et al.* 2004a) e eqüídeos (Nobre *et al.* 2004b) ocorrem a campo no semi-árido do Nordeste do Brasil. A intoxicação crônica é mais freqüente em eqüídeos, provavelmente porque a planta é mais palatável para esta espécie (Riet-Correa e Méndez 2007), e também porque equídeos são mais susceptíveis do que bovinos e ovinos à ação da monocrotalina (Cheeke 1998). Recentemente, foi demonstrado que ovinos são susceptíveis à intoxicação aguda por monocrotalina e podem ser intoxicados por uma única dose oral de cerca de 205,2 mg/kg de peso vivo. Em contrapartida, eles desenvolvem uma grande resistência a monocrotalina após a ingestão diária de doses não tóxicas (136,8 mg/kg) (Anjos *et al.* 2009, *in press*). A intoxicação aguda por *C. retusa* em ovinos ocorre após a ingestão de sementes que contêm concentrações de monocrotalina, maiores do que outras partes da planta (Nobre *et al.*

---

<sup>1</sup> Correspondências para o autor. Tel.: +55 83 34239734 fax: +55 83 34239537.  
E-mail: [franklin.riet@pq.cnpq.br](mailto:franklin.riet@pq.cnpq.br) (F. Riet-Correa).

2005, Anjos *et al.* 2009, *in press*). Ovinos ingerindo grandes quantidades da planta sem sementes aparentemente não são afetados (Anjos *et al.* 2009 *in press*). Ovinos são também resistentes à intoxicação crônica por *Senecio* spp e têm sido utilizado para o controle biológico da planta (Méndez, 1993), mas em algumas condições eles podem ser intoxicados (Ilha *et al.* 2001, Schild *et al.* 2007).

O objetivo deste trabalho foi relatar um surto de intoxicação espontâneo aguda por *Crotalaria retusa* em ovinos, e determinar se é possível a utilização de ovinos resistentes para o controle biológico desta planta.

Um surto de intoxicação aguda por *C. retusa* ocorreu no Município de Serra Negra do Norte, no Estado do Rio Grande do Norte, entre julho e agosto de 2007, em um rebanho de 150 ovinos mestiços da raça Santa Inês. O rebanho tinha sido transferido, 20 dias antes do surto, para uma área severamente invadida por *C. retusa* que estava sementando e, que tinha sido utilizada para o cultivo de arroz, milho e mandioca. Trinta e quatro (22,7%) ovinos foram afetados e morreram em aproximadamente 30 dias. O rebanho foi retirado do pasto 20 dias após o início do surto; neste momento 26 ovinos haviam morrido e 6 apresentavam sinais clínicos. Duas ovelhas foram afetadas após a retirada do rebanho do pasto. Dos 34 ovinos que morreram, cinco eram ovinos adultos e os outros tinham 3-6 meses de idade, incluindo alguns cordeiros lactentes. Machos e fêmeas foram afetados.

Os sinais clínicos foram distensão abdominal com ascite, moderada icterícia, apatia e anorexia. O curso clínico na maioria dos animais foi de 2-5 dias, mas uma ovelha morreu após manifestar sinais clínicos por um período de 21 dias. Em seis ovinos com sinais clínicos, níveis séricos de bilirrubina total e direta e atividades séricas de aspartato aminotransferase (AST), e gama glutamiltransferase (GGT) estavam aumentadas (Tabela 1).



Tabela 1. Bioquímica sangüínea de seis ovinos intoxicados espontaneamente por *C. retusa*

	GGT (U/L)	AST (U/L)	Bilirrubina total	Bilirrubina direta
Ovino 1	169	350	1,5	0,5
Ovino 2	236	480	2,2	0,4
Ovino 3	299	375	2,9	0,6
Ovino 4	267	210	6,3	1,1
Ovino 5	65	378	0,9	0,3
Ovino 6	16	88	1,1	0,5

Três ovinos foram necropsiados e examinados histologicamente. Na necropsia, os Ovinos 1 e 2, que tinham apresentado sinais clínicos durante 3-4 dias, apresentavam moderada icterícia no tecido subcutâneo e petequias, equimoses e hemorragias no tecido subcutâneo das regiões ventral e lateral do abdômen e tórax. Líquido amarelo translúcido estava presente nas cavidades abdominal e torácica. O fígado estava difusamente vermelho com aumento do padrão lobular, caracterizado por áreas irregulares intercaladas com áreas pálidas. O Ovino 1 tinha filamentos de fibrina na superfície capsular. Hemorragias e edema difuso foram observados na vesícula biliar. Hemorragia e edema estavam presentes no mesentério e parede do abomaso. O Ovino 3, que foi encontrado morto após um curso clínico de 21 dias, apresentou na necropsia discreto grau de autólise; ascite, hidropericárdio, e aumento do padrão lobular do fígado.

Ao exame histológico do fígado dos Ovinos 1 e 2 observou-se necrose hemorrágica difusa periacinar, que ocasionalmente se estendia à zona mediozonal e estava circundada por uma área de hepatócitos tumefeitos ou vacuolizados. O Ovino 3 apresentava fibrose, principalmente periportal, proliferação de células epiteliais dos ductos biliares e megalocitose. Foram observados diferentes graus de hemorragia e edema nos pulmões, abomaso e intestino.

Após o diagnóstico da intoxicação, 20 ovelhas adultas e um carneiro do rebanho afetado retornaram ao pasto em que grande parte da *C. retusa* havia sido consumida pelas ovelhas. Considerou-se que os ovinos que sobreviveram tinham consumido, repetidamente, doses não tóxicas de *C. retusa*, tornando-se resistentes, como sugerido nos experimentos de Anjos *et al.* (2009), e, portanto, poderiam consumir a planta, sem risco de intoxicação.

Os animais permaneceram no pasto até fevereiro de 2009. Durante o período a fazenda foi visitada nove vezes, em intervalos regulares, para inspeção da pastagem. Nas duas primeiras

visitas, realizadas um e três meses após a reintrodução dos ovinos na pastagem, foi realizada coleta de sangue de 20 ovelhas para a determinação das atividades séricas de AST e GGT. Em ambas as ocasiões as atividades de AST e GGT de todas as ovelhas estavam dentro dos limites normais.

Em consequência das severas chuvas, em Maio de 2008, o rebanho foi retirado da pastagem inundada. Quarenta dias após os 21 ovinos foram reintroduzidas na pastagem, juntamente com outros 100 ovinos. Nos próximos meses, um número variável de ovelhas foi mantido na pastagem. Durante todas as visitas, observou-se que os ovinos permanentemente consumiram as folhas jovens das plantas em brotação (Fig 1.) e, aparentemente, de forma preferencial a outras plantas.



Fig:1. *C. retusa* em brotação apresentando folhas jovens consumidas e galhos com partes secas.

Devido ao contínuo consumo dos brotos as plantas morreram e grandes quantidades da planta seca foram observadas durante as visitas. As plantas não produziram flores ou sementes e, no final do período, poucas ainda estavam vivas. A maioria das ovelhas pariram cordeiros saudáveis durante o período experimental. Uma ovelha morreu com sinais clínicos característicos de tétano, 10 dias após a parição. Foi necropsiada e não foram observadas lesões macroscópicas ou histológicas no fígado.

O diagnóstico de *C. retusa* foi realizado com base em dados epidemiológicos, sinais clínicos e lesões macroscópicas e histológicas, semelhantes aos relatados por Nobre *et al.* (2005). Todos os casos foram características de intoxicação aguda, com exceção do Ovino 3, que sobreviveu durante 21 dias depois dos primeiros sinais clínicos, e apresentou lesões de intoxicação crônica por monocrotalina. Resultados similares foram observados experimentalmente em oito ovinos que ingeriram doses únicas de 3-4 g/kg de peso vivo de sementes *C. retusa*. Nestes experimentos, quatro ovelhas morreram agudamente, duas tiveram intoxicação crônica, e um não teve sinais clínicos (Anjos *et al* 2009 *in press*).

Os resultados obtidos no experimento em que o rebanho permaneceu pastando no piquete invadido por *C. retusa*, demonstraram que ovinos podem ser utilizados para o controle biológico da planta. No entanto, alguns pontos devem ser levados em consideração para usar o pastoreio de ovinos para controlar *C. retusa*. Ovinos devem ser introduzidos em pastagem não sementadas de *C. retusa*. Em um experimento anterior um ovino ingeriu uma grande quantidade de partes aérea de *C. retusa* (285,6 kg em 270 dias) sem mostrar sinais clínicos nem lesões no final do experimento. Uma forma de induzir resistência, provavelmente seria introduzir gradualmente ovinos em pastagens invadidas por *C. retusa*, aumentando o tempo de permanência e a quantidade de planta ingerida. Anjos *et al.* (2009) demonstraram que ovinos ingerindo doses baixas de sementes de *C. retusa* desenvolve resistência a doses que causam intoxicação aguda.

**Agradecimentos.-** Este projeto foi financiado pelo programa Institutos do Milênio (Proc. CNPq - 420012/2005-2) e pelo Programa de Apoio a Núcleos de Excelência (PRONEX), grant N° 001/04, CNPq, FAPESQ, MCT.

## **Referências**

- Anjos B.L., Nobre V.M.T., Dantas A.F.M., Medeiros R.M.T, Neto T.S.O. Molyneux Russell J., Riet-Correa F. Poisoning of sheep by *Crotalaria retusa*: Acquired resistance by continuous administration of low doses. *Toxicon* (*In press*).
- Cheeke, P.P., 1988. Toxicity and metabolism of pyrrolizidine alkaloids. *J. Anim. Sci.* 66, 2343-2350.

- Dantas, A.F.M., Nobre, V.M.T., Riet-Correa, F., Tabosa, I. M., Júnior, G.S., Medeiros, J.M., Silva, R.M.N., Silva, E.M.N., Anjos, B.L., Medeiros, J.K.D., 2004. Intoxicação crônica espontânea por *Crotalaria retusa* (Fabaceae) em ovinos na região do semi-árido paraibano, Brasil. *Pesq. Vet. Bras.* 24 (Supl.), 18-19.
- Ilha, M.R.S., Loretti, A.P., Barros, S.S., Barros, C.S.L., 2001. Intoxicação espontânea por *Senecio brasiliensis* (Asteraceae) em ovinos no Rio Grande do Sul. *Pesq. Vet. Bras.* 21, 123-138.
- Méndez, M.C., 1993. Intoxicação por *Senecio* spp.,. In: Riet-Correa, F., Méndez, M.C. & Schild, A. L. Intoxicação por plantas e micotoxinas em animais domésticos. Editora Hemisfério do Sul do Brasil, Pelotas. 43-57.
- Nobre, V.M.T., Riet-Correa, F., Dantas, A.F.M., Tabosa, I.M., Medeiros, R.M.T., Barbosa Filho, J.M. 2004a. Intoxication by *Crotalaria retusa* in ruminants and equidae in the state of Paraíba, northeastern Brazil. In: Acamovich T., Stewart C.S., Pennycott T.W. (eds), pp. 275-279, Plant poisoning and related toxins, CAB International, Glasgow.
- Nobre, V.M.T., Riet-Correa, F. Barbosa Filho, J.M., Tabosa, I.M., Vasconcelos, J.S. 2004b. Intoxicação por *Crotalaria retusa* (Fabaceae) em equídeos no semi-árido da Paraíba. *Pesq. Vet. Bras.* 24, 132-143.
- Nobre, V.M.T., Dantas, A.F.M., Riet-Correa, F., Barbosa Filho, J.M., Tabosa, I.M., Vasconcelos, J.S.V. 2005. Acute intoxication by *Crotalaria retusa* in sheep. *Toxicon* 45, 347-352.
- Riet-Correa, F., M.C.Méndez. 2007. Intoxicação por plantas e micotoxinas. In: Riet-Correa, F., Schild, A.L., Lemos R.A.A., Borges, J.R.J. Doenças de ruminantes e equinos. 3 ed. v.2, cap.2, 100-122.
- Shild A.L., Ferreira, J.L.M., Ladeira, S.R.L., Soares, M.P., Grecco, F.B., Guim, T.N. 2007. Doenças Diagnosticadas pelo Laboratório Regional de Diagnóstico no ano de 2006. In: Ferreira, J.L.M., Ladeira, S.R.L., Shilde A.L., Ruas, J.L., Soares, M.P., Shild, A. L. Boletim do Laboratório Regional de Diagnóstico. Pelotas, 27, 9-32.

## Conclusões

- Os resultados deste estudo confirmam que a doença conhecida como “barriga d’água” é causada pela ingestão de *Tephrosia cinerea*.
- A lesão característica da intoxicação por *T.cinerea* é uma fibrose periacinar, associada a necrose e hemorragia.
- Os sinais clínicos e lesões da intoxicação por *T. cinerea* são semelhantes aos relatados na intoxicação por *Galenia africana* em ovinos e caprinos no sul da África.
- A patogenia da intoxicação por *Tephrosia cinerea* é semelhante a relatada na doença Veneno-oclusiva (DOV).
- Os resultados obtidos no experimento demonstram que ovinos podem ser utilizados para o controle biológico da *Crotalaria retusa*, quando introduzidos em pastagem não sementadas de *C. retusa* para se tornarem resistentes.

ANEXO I

**PERIACINAR LIVER FIBROSIS CAUSED BY *Tephrosia cinerea* IN SHEEP**

**K. S. Carvalho, R. M. T. Medeiros, A. F. M. Dantas, J. C. A. Santos, S. B. Severo, F. Riet-Correa**

**Short title:** Liver fibrosis caused by *tephrosia cinerea* in sheep

**Corresponding author: Franklin Riet-Correa-** Laboratório de Patologia veterinária, Centro de Saúde e Tecnologia Rural, Universidade Federal de Campina Grande, Hospital Veterinário, Avenida Universitária,S/N, Bairro Santa Cecília, Patos, PB, 58708 110, Brazil. E-mail: [franklin.riet@pq.cnpq.br](mailto:franklin.riet@pq.cnpq.br) . Fone: 55-83-3423 9735.

## Periacinar liver fibrosis caused by *Tephrosia cinerea* in sheep

K.S. Carvalho, R. M. T. Medeiros, A. F. M. Dantas, J. C. A. Santos, S. B. Severo, F. Riet-Correa

Hospital Veterinário Universidade Federal de Campina Grande, Patos 58708-110, PB, Brazil  
(KSC, RMTM, AFMD, JCAS, FRC), Laboratório Regional de Diagnóstico, Universidade Federal de  
Pelotas, Pelotas, 96010-900, Brazil (SSB).

**Abstract.** *Tephrosia cinerea* has been associated with ascites and liver fibrosis in sheep. The plant was administrated *ad libitum*, for 60-80 days, to three sheep. Other three sheep were used as control. All treated sheep had hypoproteinemia and increase  $\gamma$ -glutamyltransferase and aspartato aminotransferase activities after one week of plant ingestion. Progressive weight loss, rough hair coat, anorexia and ascites were observed after 45-60 days feeding. At necropsy, liquid was present in the abdominal thoracic and pericardic cavities, and the liver was whitish, with nodular surface and hard consistency. Upon histologic examination the main lesion of the liver was periacinar and subcapsular fibrosis associated with hemorrhages and necrosis. Electron microscopy showed swelling of endothelial cells, hyperplasia of endoplasmatic reticulum in hepatocytes, and collagenous fibers between hepatocytes and in the Disse space. The disease is similar to the poisoning by *Galenia africana* in sheep and to veno-occlusive disease.

Key words: Ascites, hepatic periacinar fibrosis, veno-occlusive disease, hepatotoxic plants, portal hypertension.

*Tephrosia cinerea*, from the Leguminosae family, had been associated with a disease in sheep characterized by ascites and progressive liver fibrosis, in the semiarid rangelands of the states of Rio Grande do Norte, Ceará<sup>4,5</sup> and Paraíba (Carvalho 2008, unpublished data), Northeastern Brazil. The disease occurs during the dry season in areas severely invaded by *T. cinerea* and sheep exhibit clinical signs of poisoning after a few weeks or months of consumption of the plant. Morbidity rate varies from 10% to 70% and fatality rate is approximately 50%. If the flock is moved to other areas without the plant, at the start of clinical signs, most affected sheep



recovered and new cases are not observed. The poisoning was reproduced experimentally in 2 sheep: one that had spontaneously recovered from the disease, which ingested the plant for 40 days, and another raised in an area free of *T. cinerea*, which ingested the plant for 230 days.<sup>4</sup> This sheep apart from the lesions characteristic of the disease showed amyloidosis of the liver and kidney<sup>4</sup>. The objective of this research was to demonstrate that *T. cinerea* is the cause of the disease and to study the pathology of the intoxication.

Six crossbred, male, 3-5 months old, Santa Inês hair sheep, weighing 14-17 kg, raised in an area without *T. cinerea* were used in the experiment.

The aerial parts of *T. cinerea* in seeding stage were collected in a farm where the disease occurs, in the municipality of Caicó, Rio Grande do Norte, during February and March 2007. The plant was dried in the shade for seven days and stored in bags. The three experimental sheep received daily the plant hay *ad libitum* and the other three sheep were used as controls and received hay of *Cynodon dactylon* (tifton grass). All sheep also received 1% of live weight of commercial diets for sheep and water *ad libitum*. During the experiment the animals were housed in individual pens and examined clinically daily.

Sheep 1, 2 and 3 showed first clinical signs of poisoning 45, 60 and 50 days after the start of ingestion, respectively. All had progressive loss of weight, apathy, rough hair coat dry, loss of appetite and moderate dehydration. Sheep 1 and 2 had bilateral abdominal distention. Translucent yellow liquid was obtained on abdominal paracentesis in the three sheep.

Blood samples were collected at the start of the experiment and every 6-9 days after the start of the ingestion. Serum  $\gamma$ -glutamyltransferase (GGT), aspartate aminotransferase (AST) activities and total protein concentrations were determined using standard methods (Schmidt and Von Forstner, 1986).

In biochemical analysis hypoproteinemia and hypoalbuminemia was observed (Figs. 1 and 2) and increased serum activities of AST (Fig. 3) and GGT (Fig. 4) in animals intoxicated.

Sheep 1 was euthanized ten days after the onset of clinical signs and sheep 2 and 3, 20 days after first signs. At necropsy, sheep 1 had two liters of clear fluid in the abdominal cavity. The liver showed fibrin filaments on the surface, diffusely nodular capsular surface and irregular dark areas (Fig. 5). The cut surface had a hard consistency and irregular dark red mixed with whitish areas. Gelatinous edema of the mesentery and porto-systemic shunts were observed.

Hepatic, mesenteric and other lymph nodes of the abdominal cavity were edematous. Dilated lymphatic vessels were seen on the wall of the gallbladder. The pericardial cavity contained, approximately 10-20 ml of yellowish liquid. Sheep 2 and 3 had similar lesions. Sheep 2 had 1.7 L of abdominal fluid, and 75 ml fluid in the thoracic cavity and 15-20 ml in the pericardial cavity. Sheep 3 sheep had 170 ml of abdominal fluid and mild hydropericardium.

Sample of organs of the thoracic and abdominal cavities and central nervous system were fixed in 10% neutral formalin, processed routinely for histological evaluation and stained by Hematoxylin and Eosin. Selected histological sections of the liver were stained with the Masson trichromic for connective tissue. Upon histologic examination the liver of the three experimental animals showed periacinar fibrosis, often forming interlobular bridges. The fibrosis was more pronounced in Sheep 1 than in Sheep 2 and 3. Two or more hepatic venules were frequently observed within fibrous tissue. The sinusoids were dilated and congested and, occasionally, the connective tissue extended between cords of hepatocytes. Necrosis and hemorrhages were observed associated with periacinar fibrosis. Occasionally, areas of necrosis and hemorrhages joined to one another.

The Glisson capsule was thickened by proliferation of connective tissue, with projections of connective tissue into the liver parenchyma. Occasionally the fibrous tissue surrounded isolated groups of hepatocytes. Hepatocytes of the subcapsular parenchyma were severely vacuolated. Mild vacuolation and single-cell necrosis were observed in the periportal and mid-zone. Moderate proliferation of epithelial cells of bile ducts and mild periportal fibrosis were also observed.

On Sheep 1 and 3, liver fragments were collected immediately after euthanasia and fixed in 2% glutaraldehyde with 2% paraformaldehyde, in 0.4 M cacodylate buffer (pH 7.4), post-fixed in 1% osmium tetroxide buffered in 0.4 M sodium cacodylate (pH 7.4), and embedded in Epon 812. Semithin sections were stained with methylene blue. Ultrathin sections were stained with lead citrate and uranyl acetate and examined with an EM109 Zeiss transmission electron microscope at 80 kV. On transmission electron microscopy on ultrastructure examination, severe swelling of the sinusoidal endothelial cells, obstructing the sinusoidal lumen with erythrodiapedesis to the Disse space was observed in both sheep examined. The hepatocytes were degenerated or necrotic with conspicuous hyperplasia of the smooth endoplasmic reticulum

associated with glycogen granules. Proliferation of collagen fibers was present in the space between hepatocytes and in the Disse space. In Sheep 3, negative images of crystals were observed within dilated smooth endoplasmic reticulum.

The results of this study demonstrate that the disease is caused by ingestion of *Tephrosia cinerea* as proposed by Santos et al.<sup>4</sup> However, clinical signs in this started 45-60 days after the start of dosing, while in the previous experiment<sup>4</sup> occurred after more than 200 days of plant consumption in a sheep that consumed only seeds of the plant during the first 143 days and hay of the whole plant afterwards. These results suggest that seeds are not toxic and that the intoxication only occurs by ingestion of the aerial parts of the plant.

The main histological lesion found in this experiment was periacinar fibrosis associated with necrosis and hemorrhage. In the initial studies done by Santos et al.<sup>4</sup> the main histological lesions were reported as periportal fibrosis. The histology of the liver of the spontaneous and experimentally cases studies by Santos et al.<sup>4</sup> were reviewed and all had mainly periacinar fibrosis, confirming that this is the main lesion of this plant poisoning. Santos et al.<sup>4</sup> also reported amyloidosis of the liver and other organs in their experimental case, suggesting that this lesion was due chronic lymphadenitis. The absence of amyloidosis in our three experimental sheep confirmed that the plant do not cause amyloidosis.

In the cases studied in this work and in the experimental cases reported by Santos et al.<sup>4</sup> the fibrosis is associated with hemorrhages and necrosis, however in spontaneous cases fibrosis may or may not be associated by hemorrhages and necrosis<sup>4</sup>. Moderate fibrosis, with absence of hemorrhages and necrosis, was observed in two animals euthanized a few weeks after being removed from pastures invaded by *T. cinerea* (Santos et al. 2007, unpublished data). These observations are in agree with the information reported by farms that animals with clinical signs can recover, and suggest that lesions, including fibrosis are reversible.

Clinical signs and lesions in *T. cinerea* poisoning are similar than those reported in *Galenia africana* poisoning of sheep and goats in southern Africa.<sup>3,8</sup> In both plants the primary lesion is peracinar liver fibrosis, but in *G. Africana* poisoning animals with advanced clinical signs may develop hypertrophy of myocytes with subsequent degeneration, necrosis and fibrosis.<sup>7</sup> These cardiac lesions were not found in poisoning by *T. cinerea*, but could occur in

more advanced cases, since according to Van Der Lugtet al<sup>8</sup> these cardiac lesions affect animals with longer clinical manifestation period and are secondary to liver damage.

The periacinar fibrosis is the main lesion observed in veno-occlusive disease (VOD), which is common in humans, cattle and dogs poisoned by pyrrolizidine alkaloids.<sup>7</sup> In VOD the primary lesion occurs in the sinusoidal endothelium, and is followed by extravasations of erythrocytes, fibrin deposits, necrosis of hepatocytes and subsequent fibrosis periacinai.<sup>2,7</sup> In *T. cinerea* poisoning, the marked swelling of endothelial cells of sinusoids, associated with extravasation of red cells and degenerative and necrotic changes of hepatocytes observed in electron microscopy suggest that the mechanism of liver damage in this poisoning is similar to that suggested in VOD. APs were not found in *Tephrosia cinerea*.<sup>4</sup>

The severe subcapsular fibrosis with projections into the liver parenchyma is the main cause of the nodular appearance of the liver surface. Periacinar fibrosis increases the intra-hepatic post-sinusoidal portal flow resistance causing increased hydrostatic pressure<sup>7</sup>, which, probably associated hypoproteinemia, is the main cause of ascites in *T. cinerea* poisoning. The portal hypertension also induces angiogenesis (neovascularization) in the periacinar region and porto-systemic shunts.

Increased serum activities of GGT and AST were observed in the first examination, 7 days after administration, reaching the maximum activity at 16 days and 39 days, respectively, suggesting that both enzymes can be used for early identification of animals affected. In semi-arid, the poisoning *T. cinerea* must be differentiated from chronic poisoning by *Crotalaria retusa* in sheep which also causes liver fibrosis and ascites, but the later also causes hepatic encephalopathy and megalocytosis.<sup>1</sup> However, for the definitive diagnosis is necessary to inspect the area where sheep are grazing to observe the presence of *T. cinerea* or *C. retusa*.

*T. cinerea* poisoning only occurs in pastures invaded by large amounts of the plant. It only occurs in degraded areas under deforestation and intensive agriculture and is associated with deterioration of the *caatinga* (vegetation of the Brazilian semi-arid). To avoid this type of soil and pasture management is the best way to prevent the intoxication.

**Acknowledgements** – This work was financially supported by the Programa Institutos do Milênio (Proc. CNPq - 420012/2005-2) e for Programa de Apoio a Núcleos de Excelência (PRONEX), grant N° 001/04, CNPq, FAPESQ, MCT.

## References

1. Dantas AFM, Nobre VMT, Riet-Correa F, Tabosa IM, Junior GS, Medeiros JM, Silva RMN, Silva EMN, Anjos BL & Medeiros JKD: Intoxicação crônica espontânea por *Crotalaria retusa* (Fabaceae) em ovinos na região do semi-árido paraibano, Brasil. *Pesq. Vet. Bras.* 24 (suppl.): 18-19, 2004.
2. Deleve L D, Shulman H M, Mcdonald G B: *Seminars in liver disease*.vol.22, n1, pp.27-41, 2002.
3. Kellerman TS, Coetzer JAW, Naudé TW, Botha CJ: *Plant poisonings and mycotoxicoses of livestock in Southern Africa*. pp. 21-52. Oxford University Press, Capetwon, 2005.
4. Santos JCA, Riet-Correa F, Dantas AFM, Barros SS, Molyneux RJ, Medeiros RMT, Silva DM & Oliveira OF: Toxic hepatopathy in sheep associated with the ingestion of the legume *Tephrosia cinerea*. *J. Vet. Diag. Invest.* **19**:690-694, 2007.
5. Shimid M, Von Forstner. In: *Laboratory testing in veterinary medicine. Diagnosis and monitoring*. pp 77-92. Boehringer Mannheim, Manheim, Germany, , 1986.
6. Silva DMF, Riet-Correa, Medeiros RMT, Oliveira OF: Plantas tóxicas para ruminantes e eqüídeos no Seridó Ocidental e Oriental do Rio Grande do Norte. *Pesquisa Veterinária Brasileira.* **26**(4): 223-236, out./dez, 2006.
7. Stalker M J, Hayes MA: Liver and biliar system. In: *Jubb, Kennedy and Palmer's Pathology of domestic animals*, ed. Maxie MG, 5<sup>th</sup> ed, v 2, pp. 297-388, , Academic Press, San Diego, 2007.
8. Van der Lugt JJ, Schultz RA, Fourie N, Hon LJ, Jordaan P. & Labuschagne L: *Galenia africana* L. poisoning in sheep and goats: hepatic and cardiac changes. *Onderstepoort J. Vet. Res.* **59**(4):323-333, 1992.

**List of figures**

Fig. 1. Mean values of serum total protein in the experimental and control groups before the administration of the plant and during the experiment.

Fig. 2. Mean values of albumin in the control group and the experimental group before the administration of the plant and during the experiment.

Fig. 3. Mean values of serum AST in the control group and the experimental group before the administration of the plant and during the experiment.

Fig. 4. Mean values of serum GGT in the control group and the experimental group before the administration of the plant and during the experiment.

Fig. 5. Liver diffusely nodular capsular surface and irregular dark areas.

Fig. 6. **A-** Periacinar fibrosis forming interlobular bridges.

Fig. 7. Two or more hepatic venules within fibrous tissue.

Fig. 8. Moderate proliferation of epithelial cells of bile ducts and mild periportal fibrosis were also observed.

Fig. 9. Moderate proliferation of epithelial cells of bile ducts and mild periportal fibrosis were also observed.

Fig. 10. Severe swelling of the sinusoidal endothelial cells, obstructing the sinusoidal lumen.

Fig. 11. Proliferation of collagen fibers in the space between hepatocytes.

## **Anexo II**



## Author Instructions – Veterinary Pathology

### Review Process

The manuscript submission and peer review process is broken down into the following 7 steps:

1. The Author submits a manuscript.
2. The Editor assigns an Associate Editor to the manuscript (this step may be omitted).
3. The Editor or Associate Editor assigns Reviewers to the manuscript.
4. The Reviewers review the manuscript.
5. The Associate Editors make recommendations (this step may be omitted).
6. The Editor makes the final decision.
7. The Editor's Assistant contacts the Author with the decision.

### Submission Process

The manuscript submission process is broken into a series of 4 screens that gather detailed information about your manuscript and allow you to upload the pertinent files. The sequence of screens are as follows:

1. A long form asking for author, title, abstract, and file quantities.
2. A screen asking for the actual file locations on your computer (via an open file dialog). After completing this screen, your files will be uploaded to our server.
3. A completion screen that will provide you with a unique identification number for your manuscript.
4. An approval screen that will allow you to verify that your manuscript was uploaded and converted correctly.

Before submitting a manuscript, please gather the following information:

- All Authors
  - First Names, Middle Names/Initials, Last Names
  - Postal Addresses
  - Work Telephone Numbers
  - E-mail addresses
- Author cover letter
- Title and Running Title (you may copy and paste this from your manuscript)
- Abstract (you may copy and paste this from your manuscript)
- Keywords (When choosing your keywords, use the list at the following Web site: <http://www.nlm.nih.gov/mesh/meshhome.html>.)
- Manuscript files in Word format only
- Figures in external files only
- Contact information (e-mail address and institution) of desired peer reviewers (if any)

After the manuscript is submitted, you will be directed to a page that will allow you to review your converted manuscript. If the conversion is not correct, you can replace or delete your manuscript files as necessary. After you have reviewed the converted files, you must click on "Approve Manuscript." This link will have a red arrow → next to it. Throughout the system, red arrows → reflect pending action items that you should address.

### Getting Help

If you need additional help, you can click on the help signs



spread throughout the system. A help dialog will

pop up with context-sensitive help.

### Manuscript Status

After you approve your manuscript, you are finished with the submission process. You can access the status of your manuscript at any time via:

1. Logging into the system with your password
2. Clicking on the link represented by your manuscript tracking number and abbreviated title
3. Clicking on the "Check Status" link at the bottom of the displayed page

This procedure will display detailed tracking information about where your manuscript is in the submission/peer-review process.

### Starting

The manuscript submission process starts by pressing the "Submit Manuscript" link on your "Home" page. Please make sure you have gathered all the required manuscript information listed above **BEFORE** starting the submission process.

Please press HOME to continue.

### Recommended Utilities



(For PC users)



(For Mac users)



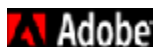

(PDF Viewer)

## IMPORTANT CHANGES IN MANUSCRIPT SUBMISSION, REVIEW, AND PUBLICATION!

### SUBMISSION OF MANUSCRIPTS

AllenTrack is the online manuscript tracking system provided by Allen Press. Using this system, all aspects of the review process are carried out online. After September 1, 2003, online submission will be required, except in special circumstances. To submit an article online, please go to the journal's AllenTrack website at <http://vetpathol.allentrack.net/>.

If you do not have access to the necessary resources for online submission, please send one copy of your manuscript; a cover letter giving the corresponding author's address, telephone and FAX numbers, and Email address; a diskette or CD containing the text of your article in Word format; and one copy of your tables and figures to the Editorial Office of *Veterinary Pathology* at the following address:

*Veterinary Pathology* Editorial Office P.O. Box 4264 Cary, NC 27519 PHONE/FAX: (919) 439-3788

[Email: vetpath@nc.rr.com](mailto:vetpath@nc.rr.com)

Authors are urged to consult a recent issue of the journal and follow the style therein as closely as possible. *Veterinary Pathology* will also review, if suitable for consideration, manuscripts prepared according to the "Uniform Requirements for Manuscripts Submitted to Biomedical Journals" (*The New England Journal of Medicine* 336:309-316, 1997). Please indicate in your cover letter and as a footnote on the title page of your manuscript that you have prepared your manuscript in the Uniform Requirements format.

Only original papers written in English will be accepted.

The acceptance and publication of a manuscript is based solely on scientific merit as determined by stringent peer review. However, due to the competitive, controversial, or specialized nature of their manuscript, authors may provide the editorial staff with a list of potential reviewers for their work. Final selection of reviewers will be determined by the editorial staff and, where appropriate, the Editorial Board.

### **Ethical Treatment of Animals**

By submitting a manuscript to *Veterinary Pathology*, the author indicates that animal care and experimentation were carried out in accordance with all applicable institutional, local, and national guidelines. These guidelines may include, but are not solely limited to, the National Institutes of Health's *Guide to the Care and Use of Laboratory Animals* that can be obtained from the NIH Office of Laboratory Animal Welfare at their website <http://grants.nih.gov/grants/olaw/olaw.htm> and the *Guide for the Care and Use of Agricultural Animals in Agricultural Research and Teaching* available from the Federation of Animal Science Societies through their website at <http://www.fass.org/>.

### **Prior or Duplicate Publication**

In the cover letter accompanying the manuscript the author should always make a full statement to the editor about all submissions and previous reports that might be regarded as prior or duplicate publication of the same or very similar work. Copies of such material should be included with the submitted paper as Word or PDF files that are uploaded to Allen Track as supplemental information files. ***Veterinary Pathology* does not endorse activities related to redundant publication and will make every effort to monitor, investigate, and report such activities through appropriate channels.**

### **Conflict of Interest Policy**

It is in the best interest of authors and reviewers to learn of any potential conflict of interest before initiating a review. Such information will not alter established editorial and review policies, but will assist the editorial staff in avoiding any potential conflicts that could give the appearance of a biased review.

### *Authors*

Many authors of manuscripts published in *Veterinary Pathology* cite the source(s) of support for the work in the Acknowledgment section. The Editorial Board encourages this practice, but requires it in only one instance: If the study evaluates a commercial or potentially commercial pharmaceutical product or medical device, the authors must divulge any and all financial support in a cover letter submitted when the manuscript is submitted for initial review. Such information will be held in confidence by the editor, but, if the manuscript is accepted for publication, the editor will discuss with the authors how such information is to be communicated to the reader.

Because review articles, commentaries, and letters to the editor require selection and interpretation of the literature or the justification of a scientific opinion, it is expected that authors of such material will not have any financial interest in a company (or its competitor) that makes a product discussed in the submission.

Publication of papers dealing with a commercial or potentially commercial pharmaceutical product or medical device does not convey or imply an endorsement by the journal *Veterinary Pathology* or the American College of Veterinary Pathologists.

### *Reviewers*

Potential reviewers of all manuscripts submitted to *Veterinary Pathology* are asked to consider carefully any potential conflicts of interest they may have in reviewing a manuscript. Such conflict could range from a simple collaborative research or previous faculty-student mentoring relationship to a commercial or research conflict between the reviewer and one or more of the authors in a competitive business or academic environment. Such associations or relationships usually do not disqualify a potential reviewer; however, if a reviewer is concerned about a possible conflict, the circumstances should be discussed with the Editorial Assistant or Editor-in-Chief. We expect that reviewers with a serious conflict of interest will disqualify themselves from reviewing a manuscript.

### **Transfer of Copyright**

In order to publish your manuscript we require a signed Copyright Transfer Agreement from one author (usually the corresponding author) with the understanding that all authors have seen and agree to the contents of the manuscript. Employees of the Federal Government are required to indicate this on the same form. Access the Copyright Transfer Agreement form at this link: <http://vetpathol.allentrack.net/html/VETP-Copyright-Transfer-Agreement.pdf>

Return the signed Copyright Transfer Agreement to:

*Veterinary Pathology* Editorial Office P.O. Box 4264 Cary, NC 27519

Or it may be sent electronically with a scanned signature to: [vetpath@nc.rr.com](mailto:vetpath@nc.rr.com)

For permission to reproduce material from articles published in *Veterinary Pathology*, please contact Wendy Coe, Executive Director, ACVP at [wcoe@acvp.org](mailto:wcoe@acvp.org) or by phone at 608-443-2466 .

### **GENERAL INFORMATION FOR ALL TYPES OF MANUSCRIPTS**

#### **Margins, Legibility**

Electronic text files should be submitted as Word files. Tables may be submitted as Word or Excel files. A common typeface, such as Courier should be used at 10 (pica) or 12 (elite) characters per inch. Margins on all sides should be at least 25 mm (1 inch) with no right justification. All sections of the manuscript should be double-spaced. Every page should be numbered. Line numbers are added by AllenTrack when the Word file containing the manuscript is converted to PDF format.

If a manuscript must be submitted as hard copy, submit a single copy on white paper. Paper should be either 8.5 x 11 inches (215 x 280 mm) in size or A4 paper (210 x 297 mm). Laser printing or comparable print quality is required. A diskette or CD containing a cover letter in Word format, the manuscript text in Word format, and tables in Word or Excel format should be included. If you are unable to submit electronic files,

#### **Arrangement**

There are more specific guidelines for full-length manuscripts and brief communications/case reports; however, the general arrangement of the sections of the manuscript is the following:

1. Author cover letter 2. Title page 3. Abstract 4. Key words 5. Introduction 6. Materials and methods 7. Results 8. Discussion 9. Acknowledgments 10. References 11. Request for reprints information 12. Tables 13. Figure legends

For full-length manuscripts, sections should include Author cover letter, Abstract, Introduction (untitled), Materials and Methods or Case History, Results, Discussion, Acknowledgments, References, Tables, and Figure Legends. For brief communications/case reports, only Author cover letter, Abstract, Acknowledgments, References, Tables, and Figure Legend headings should be used. The format for review articles and animal models articles is flexible and depends upon the nature of the article. Discussion with the appropriate Associate Editor (listed in the front of each issue of the journal) and examination of similar material published in the journal will help authors determine the appropriate format.

### Use of Case Numbers

Number cases starting with case No. 1, regardless of your particular numbering system, and include them in all sections of the manuscript where the cases are described or discussed (e.g., case Nos. 1-10, case Nos. 2, 3, and 5). Manuscripts that do not have case numbers in the text, tables, or figure legends will be returned for correction, unless only one animal or tissue is reported.

### Citation of Figures, Tables, Footnotes, etc.

Figures and tables should be cited in numerical order in the text. Footnotes are used for tables only and are designated by symbols used in the following progression (\*, †, ‡, §, ¶, #, ¶, \*\*, etc.). Notes within the text, such as name and location of a manufacturer, are put in parentheses at the appropriate location.

### Nomenclature and Abbreviations

Only abbreviations in common use (e.g., DNA, HE) and only metric units of measurement are accepted. Keep abbreviations to a minimum and define them at first mention in **each** section, for example, neuron specific enolase (NSE). Avoid abbreviations in the Abstract.

Use the anatomic terminology of the *Nomina Anatomica Veterinaria* (fourth edition, Published by the International Committees on Veterinary Gross Anatomical Nomenclature, Veterinary Histological Nomenclature, and Veterinary Embryological Nomenclature under the financial responsibility of the World Association of Veterinary Anatomists. Z?lt;/span> and Ithaca, New York, 1994). For listing the genetic strains of mice, refer to the *Handbook on Genetically Standardized JAX Mice* available from the Jackson Laboratory at <http://jaxmice.jax.org/library/requests.html>) and *Mouse Nomenclature Rules and Guidelines* online at <http://www.informatics.jax.org/mgihome/nomen/table.shtml>.

### Title Page

The first page should carry the full title of the paper (punctuation is discouraged, but colons are acceptable), the names and locations of the institutions where the work was conducted (with the authors' initials in parentheses after the appropriate institution), and a short title for use as a running head.

**Only those persons who actually contributed to the manuscript should be listed as authors.** "Those who have given technical assistance or moral or financial support or supplied equipment" should be recognized in the Acknowledgments (McNab SM: Coping with Clutter in a Scientific Paper. *European Science Editing* 45: 8, 1992). Linnean nomenclature should be included in the title for all but common domestic species.

**The address, telephone number, FAX number, and Email address of the corresponding author should be placed at the bottom of the title page.**

## Key Words

Identify three to eight key words and place them after the Abstract in alphabetical order. Use terms from the medical subject headings (MeSH) list of Index Medicus <http://www.nlm.nih.gov/mesh/meshhome.html>; if suitable MeSH terms are not yet available for recently introduced terms, current terms may be used. The type of animal, the organ system studied, and the methods used should always be listed.

## Tables

Tables should be presented on separate pages and placed after the text in numerical order rather than incorporated into it. Tables may also be submitted as separate Word or Excel files. Tables should be identified with Arabic numerals. The heading or title of the table should be complete enough that the reader is able to understand the table without reference to the text. All parts of a table must be double-spaced and in full-size type. Omit all vertical lines from the table format.

## Illustrations

All illustrations must be identified with Arabic numerals. They must have a legend and should be numbered consecutively and mentioned consecutively in the text. Do not use Fig. 1a, 1b, 1c, etc. except for different staining techniques on the same sample, preferably on the same microscopic field (e.g., HE and avidin-biotin peroxidase complex method).

Digital images of high quality only will be accepted. Images should be saved at a minimum of 300 pixels per inch and at 90 mm (one column width) or 180 mm (two column widths) wide. Figure files should be saved as TIF files using an IBM-compatible rather than a Mac format. Image modification or enhancement should be limited to that obtainable by ordinary photographic techniques. Micrographs cannot contain photographic or tissue artifacts. In gross photographs and photomicrographs, correct anatomic orientation should be maintained; for instance, the surface of the skin should be at the top of the figure. Do not give magnifications in figure legends. Length or scale bars are optional, unless required for interpretation of the image. If these are required, include a bar or scale about 1 cm long and give its equivalent (10, 25, 100  $\mu$ , etc.) in the legend. Length bars should be placed in the lower right hand corner of the figure. Figure numbers should be placed in the lower left hand corner and should be arial font at size 14. If appropriate, figures may be grouped as a plate with edges directly apposed and no border. Plates must consist of sequentially numbered figures, in the appropriate order, that form a square or rectangle. See recent issues of the journal for examples of appropriate figure arrangement in plates. The maximum size for a plate is 180 mm wide and 210 mm high. Each figure file should contain a single figure or plate.

If you are unable to obtain digital images, please indicate this in your cover letter and submit one copy of each figure to the Editorial Office by mail. Figures should be printed on photo quality glossy paper. The figure number, corresponding author's name, and the top of each figure (indicated with an arrow) should be lightly penciled on the back of each figure. Individual figures must be printed at a width of 90 or 180 mm and a length of not more than 210 mm.

If color or contrast in your figures is unacceptable, the Editorial Office may make suitable adjustments. The editor reserves the right to regroup figures as required to meet typesetting requirements.

For the style of x and y axes in graphs, please check *Illustrating Science: Standards for Publication* available from the Council of Science Editors at <http://www.councilscienceeditors.org/publications/catalog.cfm>.

Please note, it is not the policy of Veterinary Pathology to review manuscript figures in color and then publish in black and white. The figures that are reviewed must be the figures that are published. The full cost for color illustrations must be borne by the author. Authors will be allowed one free color plate and US \$450 for each additional plate. The author will be billed directly by: ACVP Executive Offices, 7600 Terrace Avenue Suite 203

Middleton, WI 53562. Tel: (608) 833-8725 . Fax: (608) 831-5122. E-mail: info@acvp.org . Color proofs will be sent for the author's approval prior to publication.

### Figure Legends

Figure legends should be placed in a separate section at the end of the manuscript and written in the following style:

Fig. 1. Organ or tissue; animal identification, Case No. Sentence description of the change that is visible in the figure. Complete staining method with names of stains and counterstains. Bar = X ?m.

### References

In the text, citations should be in superscript, have no parentheses, and follow all punctuation marks (e.g., Previous studies have shown that mice are good models of this disease.<sup>1,7,9-11</sup>). The reference list should be arranged alphabetically and references numbered consecutively. Journal abbreviations should be those used in Index Medicus. The following are the styles for references:

**Article in a journal:** Holman RT, Wiese HF, Smith AN: Essential fatty acid deficiency. *Am J Pathol* 95:255-257, 1976

**Supplement in a journal:** Nardley HJ: Sterols and keratinization. *Br J Dermatol* 81 (Suppl 2):29-42, 1969

**Chapter in a book or dissertation:** Sligh EG: Neutral lipid storage disease. In: *Biochemistry of Lipids*, ed. Dyer WJ, 5th ed., pp. 471-476. Academic Press, London, England , 1956

**Book:** Jones FG, Taylor QR: *Anatomy of the Cat*, 2nd ed., vol. 1, pp. 20-35. Academic Press, London, England , 1989

Only published materials or material that has been accepted for publication and is in press should be listed in the References section. In the case of "in press" papers, a copy of the letter of acceptance should accompany the manuscript. Personal communications, personal observations, and information from public databases should be cited in parentheses in the text (e.g., J. B. Williams, personal communication).

### Request for Reprints

At the end of the References section, give the precise postal address, including the country, of the author to whom requests for reprints are to be sent. It is also very helpful to include an email address if possible.

### FULL-LENGTH MANUSCRIPTS

#### Abstract

Each full-length paper must begin with an informative, rather than descriptive, abstract of 250 words or less that summarizes the essential data and is a concise, factual condensation of the article. The breed, age, and number of animals should be stated. Absolute numbers of subjects (either animals or tissue samples) should be given with the percentage in parentheses, for example, "and 75/250 (30%) of the tissues stained positively." Authors can utilize the "structured abstract format," if this format is appropriate for their subject matter. Please see "More Informative Abstracts Revisited" (*Annals of Internal Medicine* 113:69-76, 1990), "Proposal for More Informative Abstracts of Clinical Articles" (*Annals of Internal Medicine* 106:598-604, 1987), and "Uniform Requirements for Manuscripts Submitted to Biomedical Journals" (*The New England Journal of Medicine* 336:309-316, 1997).

**Text**

Full-length manuscripts should consist of sections in the following order: an Introduction (untitled), Materials and Methods or Case History (labeled), Results (labeled), Discussion (labeled), References (labeled), Tables (individually labeled), and Figure Legends (labeled). Please use logical subheadings to ensure that no more than one page of text would appear in the printed journal without a heading or subheading.

**BRIEF COMMUNICATIONS AND CASE REPORTS****Abstract**

Abstracts for brief communications and case reports are limited to 150 words.

**Text**

Brief communications and case reports are published together in the Brief Communications section of the journal. These manuscripts should have the same structure as full length manuscripts but in much shorter form. Section headings are used only for the Abstract, Acknowledgements, and References. Please use logical subheadings to ensure that no more than one page of text would appear in the printed journal without a heading or subheading. Brief communications may be about any suitable subject that does not warrant a full paper. If a brief communication presents a case report, this report must provide a unique or outstanding pathologic description of general interest to *Veterinary Pathology* readers; it is not sufficient to be the first report of an entity in one species of animal. Case reports that do not meet this criterion will be returned to the author without review.

Brief communications, including illustrations, tables, and references, should not exceed two to three printed pages, usually six manuscript pages. References should be limited to ten.

**LETTERS TO THE EDITOR**

Letters to the Editor are considered for publication provided they have not been submitted or published elsewhere. Letters should be submitted via the AllenTrack online system at <http://vetpathol.allentrack.net/>.

Subject matter can include, but is not limited to, recently published manuscripts, current medical issues, and issues relevant to The American College of Veterinary Pathologists.

All individuals submitting a letter must sign or be willing to sign the letter and must provide their full name, title, institutional affiliation, and address. The principal submitter should also provide telephone and FAX numbers and an Email address. All individuals submitting a letter must disclose any financial associations or other possible conflicts or interest related to the letter.

We will acknowledge receipt of your letter and will notify you when a decision has been made about publication.

**BOOK REVIEW ACTIVITIES**

*Veterinary Pathology* reviews books and other educational materials that would be of interest to its readership and the members of the American College of Veterinary Pathologists.

Books reviews are published on a regular basis. Titles of reviewed books can be located in the table of contents.

If you would be interested in serving as a reviewer for a book in your area of expertise or can suggest books the journal should review, please contact Dr. Matti Kiupel ([kiupel@dcpah.msu.edu](mailto:kiupel@dcpah.msu.edu)).



## ANIMAL MODELS SECTION

The Animal Models section features important topics in disease modeling, including genetically modified animal models, technical advances in animal model development and evaluation, novel models and their applications, and new applications for existing models. Guidelines for articles to be submitted to this section were published in the September, 2000, issue of *Veterinary Pathology*.

If you would be interested in writing an Animal Models article, providing topics for such articles, or serving as a potential reviewer for Animal Models articles, please contact Dr. Rani Sellers (rsellers@acom.yu.edu) or Dr. Trent Schoeb (trs@aub.edu) Associate Editors for Animal Models.

## REVIEW ARTICLES

*Veterinary Pathology* publishes review and mini-review articles on a regular basis. Review articles may be comprehensive or focused on a subject of interest to the readership of the journal and the members of the American College of Veterinary Pathologists.

If you would be interested in writing a comprehensive or focused review article, providing topics for review articles, or serving as a potential reviewer for review articles, please contact Dr. Carl Alden, Editor in Chief (<mailto:carl.alden@mpi.com>)

## PAGE PROOF CORRECTIONS

Corrected page proofs must be returned to Allen Press within 48 hours of receipt. Only typographical errors will be corrected. Inquiries regarding proofs should be directed to Joy Richmond, Allen Press, 810 East 10<sup>th</sup> Street, Lawrence, KS 66044. Telephone: 800-627-0326 x121, FAX: (785)843-1244, Email: [jrichmond@allenpress.com](mailto:jrichmond@allenpress.com).

## MANUSCRIPT REVIEW PROCESS

Information about the status of a manuscript in the review process for which you are the corresponding author can be obtained on the AllenTrack website at <http://vetpathol.allentrack.net/>.

At the discretion of the Editor-in-Chief, manuscripts may be returned without review if important submission information is missing, if the manuscript is improperly formatted, or if the subject matter is not of general interest for the readers of *Veterinary Pathology*.

Identification of appropriate reviewers and initial review by two experts in the field requires approximately 4 weeks. Evaluation of the reviewed manuscript and initial decision by the editor requires about one week.

The reviewed manuscript is returned to the author with an editorial decision (accept, reject, revise) and recommendations.

There is no deadline for the return of revised manuscripts to *Veterinary Pathology*; however, if the manuscript is not returned within one year, it is considered inactive. If a manuscript has been inactive for an extended period of time, it may, at the discretion of the Editor, be withdrawn from the review process.

Revised manuscripts are returned to the original reviewers for final approval. Evaluation of the revised manuscript and final reviews by the editor require about two weeks.

In cases of conflicting reviews, manuscripts are sent to a third reviewer, usually a member of the Editorial Board, to adjudicate the editorial decision.

A final decision (accept, reject, revise) is made by the editor. Authors and reviewers are notified of the final decision. If the manuscript is accepted, the corresponding author of a manuscript must sign a Copyright Transfer Agreement and return it to:

*Veterinary Pathology* Editorial Office P.O. Box 4264 Cary, NC 27519

Or it may be sent electronically with a scanned signature to: [vetpath@nc.rr.com](mailto:vetpath@nc.rr.com)

Copyright Transfer Agreement forms may be downloaded from <http://vetpathol.allentrack.net/html/VETP-Copyright-Transfer-Agreement.pdf>. Manuscripts are not sent to the publisher for typesetting until all original signed Copyright Transfer Agreements have been received.

When Copyright Transfer Agreements have been received, the manuscript is prepared for the publisher. The printer copyedits and composes the text, figures, and tables. The corresponding author receives page proofs approximately three to four months after the manuscript is sent to the printer. Concerns about the status of a manuscript when at the printer should be directed to Joy Richmond ([jrichmond@allenpress.com](mailto:jrichmond@allenpress.com)), Managing Editor, *Veterinary Pathology*, at Allen Press. If there are color plates in the manuscript, the author will be billed for cost of producing the color plate(s) at a later date. Billing is done through the American College of Veterinary Pathologists management office.

The editor determines in which issue the manuscript will be published and reserves the right to move a manuscript to a subsequent issue due to page limitations and the production schedule. The editor can expedite or delay an individual manuscript depending on the focus of an issue, timeliness of the manuscript, and the needs of the journal. The production schedule and tentative issue of publication for an accepted manuscript can be found at the journals HighWire website <http://www.vetpathology.org/>.

Manuscripts are published in both paper form by Allen Press and in electronic form by HighWire Press. Electronic and paper versions of each manuscript are identical.

**ANEXO III**

## Spontaneous acute poisoning by *Crotalaria retusa* in sheep and biological control of the plant with sheep

K. S. Carvalho<sup>a</sup>, A. F. M. Dantas<sup>a</sup>, R.M. T. Medeiros<sup>a</sup>, F. Riet-Correa<sup>2</sup>

<sup>a</sup> Laboratório de Patologia veterinária, Centro de Saúde e Tecnologia Rural, Universidade Federal de Campina Grande, Hospital Veterinário, Patos, Avenida Universitária,S/N, Bairro Santa Cecília, Patos, PB, 58700-310, Brazil.

### Abstract

After the diagnosis of acute *Crotalaria retusa* poisoning, 21 adult sheep from the affected flock were returned to the paddock and still consuming the sprouting plants. Due to the continuous consumption increasing amounts of dry plants were observed. The sheep had neither clinical signs nor biochemical alterations and delivered healthy lambs during the experimental period. Results obtained in this experiment demonstrated that sheep can be used for the biologic control of *C. retusa*.

KEY WORDS: *Crotalaria retusa*, sheep, acute poisoning, biologic control.

Acute poisoning by *Crotalaria retusa* in sheep (Nobre *et al.* 2005) and chronic poisoning in sheep (Dantas *et al.*, 2004) cattle (Nobre *et al.*, 2004a) and equidae (Nobre *et al.* 2004b) occur in the semiarid range lands of Northeastern Brazil. It is more frequent in equidae, probably because the plant is more palatable for this species (Riet-Correa and Méndez 2007), and also because horses are more susceptible than cattle and sheep to monocrotaline poisoning (Cheeke 1998). Recently it was demonstrated that sheep are susceptible to acute intoxication by monocrotaline being intoxicated by a single oral dose of approximately 205.2 mg /kg bw. In contrast, they develop strong resistance to monocrotaline after the daily ingestion of non toxic doses (136.8 mg/kg) (Anjos *et al.* 2009, *in press*). Acute poisoning by *C. retusa* in sheep occurs after the ingestion of seeds that contain higher concentrations of monocrotaline than other parts of the

---

<sup>2</sup> Corresponding author. Tel.: +55 83 34239734, fax: +55 83 34239537.  
E-mail: [franklin.riet@pq.cnpq.br](mailto:franklin.riet@pq.cnpq.br) (F. Riet-Correa).

plant (Nobre *et al* 2005, Anjos *et al* 2009, *in press*). Sheep ingesting high amounts of non seeding plants apparently not affected (Anjos *et al.* 2009 *in press*). Sheep is also resistant to chronic *Senecio* spp poisoning and have been used for the biological control of the plant (Méndez, 1993), but in some conditions they can be intoxicated (Ilha *et al.* 2001, Schild *et al.* 2007).

The objective of this work was to report an outbreak of spontaneous acute poisoning by *Crotalaria retusa* in sheep, and to determine if is possible to use resistant sheep for the biologic control of this plant.

An outbreak of acute poisoning by *C. retusa* occurred in the municipality Serra Negra do Norte, in the state of Rio Grande do Norte, between July and August 2007, in a flock of 150 hair Santa Inês and crossbred sheep. The flock had been transferred, 20 days before the outbreak, to an area severely invaded by seeding *C. retusa*, which were used for rice, corn and cassava cultivation. Thirty four (22.7%) sheep were affected and died in approximately 30 days. The flock was moved from the paddock 20 days after the start of the outbreak; at this time 26 sheep had died and 6 had clinical signs. Two sheep became affected after the withdrawn of the flock from the paddock. Of the 34 sheep that died, five were adult sheep and the other were 3-6 months old, including some lactating lambs. Males and females were affected.

Clinical signs were abdominal distention with ascites, moderate jaundice, apathy and anorexia. The clinical course in most animals was of 2-5 days, but one sheep died after a clinical manifestation period of 21 days. In six sheep with clinical signs, serum levels of total and direct bilirubin and serum activities of aspartate aminotransferase (AST), and  $\gamma$ -glutamyltransferase (GGT) were increased (Table 1).

Three sheep were necropsied and examined histologically. At necropsy, Sheep 1 and 2, that had clinical signs for 3-4 days, had moderate jaundice of the subcutaneous tissue and petechial hemorrhages and ecchymoses of the subcutaneous tissue of the ventral and lateral regions of the abdomen and thorax. Yellowish translucent liquid was present in the abdominal and thoracic cavities. The liver was diffusely red with enhanced lobular pattern and red-dark irregular areas, intermixed with pale areas. Sheep 1 had fibrin filaments in the capsular surface. Diffuse hemorrhages and edema were observed in the gall bladder. Hemorrhages and edema were present in the mesentery and wall of the abomasums. Sheep 3, that was found dead after a clinical course

of 21 days had some degree of autolysis. Ascites, hydropericardium, and enhanced lobular pattern of the liver were observed at necropsy.

Upon histologic examination the liver of Sheep 1 and 2 revealed diffuse periportal hemorrhagic necrosis, occasionally extending to the mid-zone and bordered by an area of swollen or vacuolated hepatocytes. Sheep 3 had fibrosis, mainly periportal, proliferation epithelial bile duct cells, and megalocytosis. Different degrees of hemorrhages and edema were observed in lung, abomasum and intestine.

After the diagnosis of the intoxication, 20 adult sheep and one ram from the affected flock were returned to the paddock in which most *C. retusa* had been consumed by the sheep. It was considered that surviving sheep had consumed repeatedly non toxic doses of *C. retusa* becoming resistant, as suggested in the experiments reported by Anjos *et al.* (2009), and therefore will consume the plant without risk of intoxication. The animals stayed in the paddock until February 2009, during this period the paddock was visited 9 times at regular intervals for inspection of the pasture. In the two first visits, realized one and three months after the reintroduction of the sheep in the paddock, blood was collected from the 20 sheep for the determination of serum activities of AST and GGT. In both occasions AST and GGT activities of all sheep were within normal range.

In consequence of severe rains, in May 2008, the flock was removed from the paddock, which was flooded. Forty days after, the 21 sheep were reintroduced in the paddock together with other 100 sheep. In the next months a variable number of sheep was maintained in the paddock. During all visits it was observed that sheep permanently consumed the young leaves of the sprouting plants (Fig 1), apparently preferentially to other plants. Due to the continuous consumption of the regrows the plants died and increasing amounts of dry plants were observed during the visits. The plants did not produce flowers or seeds and at the end of the period very few plants still alive. Most ewes delivered healthy lambs during the experimental period. One ewe died with clinical signs characteristic of tetanus 10 days after lambing. It was necropsied and no gross or histologic lesions were observed in the liver.

The diagnosis of *C. retusa* poisoning was performed based on epidemiologic data, clinical signs and gross and histologic lesions, similar to those reported by Nobre *et al.* (2005). All cases were characteristics of acute poisoning, except Sheep 3, which survived for 21 days

after first clinical signs, and had lesions of chronic monocrotaline poisoning. Similar results were observed experimentally in a group of eight experimental sheep that ingested single doses of 3-4 g/kg body weight of *C. retusa* seeds. In those experiments four sheep died acutely, two had chronic intoxication, and one had no clinical signs (Anjos *et al* 2009 in press).

Results obtained in the experiment in which the flock still grazing in the paddock invaded by *C. retusa* demonstrated that sheep can be used for the biologic control of the plant. However, some points had to be taken into account to use grazing sheep to control *C. retusa*. Sheep should be introduced in pastures with non seeding *C. retusa*. In a previous experiment a sheep ingested great amounts of the aerial parts of *C. retusa* (285,6 kg in 270 days) without showing neither clinical signs nor lesions at the end of the experiment. A probably way to induce resistance would be to introduce sheep gradually in pastures invaded by *C. retusa*, increasing the time of permanence and the amount of plant ingested. Anjos *et al.* (2009) demonstrated that sheep ingesting low doses of *C. retusa* seeds develop resistance to doses that cause acute poisoning.

### References

- Anjos, B.L., Nobre, V.M.T., Dantas, A.F.M., Medeiros, R.M.T, Neto, T.S.O. Molyneux, R.J., Riet-Correa F., 2009. Poisoning of sheep by *Crotalaria retusa*: Acquired resistance by continuous administration of low doses. *Toxicon* (*In press*).
- Cheeke, P.P., 1988. Toxicity and metabolism of pyrrolizidine alkaloids. *J. Anim Sci.* 66, 2343-2350.
- Dantas, A.F.M., Nobre, V.M.T., Riet-Correa, F., Tabosa, I. M., Júnior, G.S., Medeiros, J.M., Silva, R.M.N., Silva, E.M.N., Anjos, B.L., Medeiros, J.K.D., 2004. Intoxicação crônica espontânea por *Crotalaria retusa* (Fabaceae) em ovinos na região do semi-árido paraibano, Brasil. *Pesq. Vet. Bras.* 24 (Supl.), 18-19.
- Ilha, M.R.S., Loretto, A.P., Barros, S.S., Barros, C.S.L., 2001. Intoxicação espontânea por *Senecio brasiliensis* (Asteraceae) em ovinos no Rio Grande do Sul. *Pesq. Vet. Bras.* 21, 123-138.

- Méndez, M.C., 1993. Intoxicação por *Senecio* spp., In: Riet-Correa, F., Méndez, M.C. & Schild, A. L. Intoxicação por Plantas e Micotoxinoses em animais Domésticos. Editora Hemisfério do Sul do Brasil, Pelotas. 43-57.
- Nobre, V.M.T., Riet-Correa, F., Dantas, A.F.M., Tabosa, I.M., Medeiros, R.M.T., Barbosa Filho, J.M. 2004a. Intoxication by *Crotalaria retusa* in ruminants and Equidae in the state of Paraíba, northeastern Brazil. In: Acamovich T., Stewart C.S., Pennycott T.W. (eds), pp. 275-279, Plant poisoning and related toxins, CAB International, Glasgow.
- Nobre, V.M.T., Riet-Correa, F. Barbosa Filho, J.M., Tabosa, I.M., Vasconcelos, J.S. 2004b. Intoxicação por *Crotalaria retusa* (Fabaceae) em eqüídeos no semi-árido da Paraíba. Pesq. Vet. Bras. 24, 132-143.
- Nobre, V.M.T., Dantas, A.F.M., Riet-Correa, F., Barbosa Filho, J.M., Tabosa, I.M., Vasconcelos, J.S.V. 2005. Acute intoxication by *Crotalaria retusa* in sheep. Toxicon 45, 347-352.
- Riet-Correa, F., M.C.Méndez. 2007. Intoxicação Por Plantas e Micotoxinas. In: Riet-Correa, F., Schild, A.L., Lemos R.A.A., Borges, J.R.J. Doenças de Ruminantes e Equinos. 3 ed. v.2, cap.2, 100-122.
- Schild A.L., Ferreira, J.L.M., Ladeira, S.R.L., Soares, M.P., Grecco, F.B., Guim, T.N. 2007. Doenças Diagnosticadas pelo Laboratório Regional de Diagnóstico no ano de 2006. In: Ferreira, J.L.M., Ladeira, S.R.L., Shilde A.L., Ruas, J.L., Soares, M.P., Schild, A. L. Boletim do Laboratório Regional de Diagnóstico. Pelotas, 27, 9-32.



Table 1. Blood biochemistry in six sheep spontaneously poisoned by *C. retusa*

	GGT (U/L)	AST (U/L)	Total bilirubin	Direct bilirubin
Sheep 1	169	350	1,5	0,5
Sheep 2	236	480	2,2	0,4
Sheep 3	299	375	2,9	0,6
Sheep 4	267	210	6,3	1,1
Sheep 5	65	378	0,9	0,3
Sheep 6	16	88	1,1	0,5

## Anexo IV

## Guide for Authors – *Toxicon*

An Interdisciplinary Journal on the Toxins Derived from Animals, Plants and Microorganisms  
Official Journal of The International Society on Toxinology

Submission of Papers It is a condition of publication that all manuscripts must be submitted in English to the *Toxicon* submission and review website, <http://ees.elsevier.com/toxcon/>.

Authors are requested to transmit the text and art of the manuscript in electronic form to this address. Each manuscript must also be accompanied by a cover letter outlining the basic findings of the paper and their significance. The Editors welcome submissions by the authors of the names and addresses of up to five individuals who could expertly review the paper, and who are not from the same institutions as the authors. The Editors reserve the right to use these or other reviewers. Should you be unable to provide an electronic version, please contact the editorial office prior to submission at e-mail: [authorsupport@elsevier.com](mailto:authorsupport@elsevier.com) Submission of a paper implies that it has not been published previously, that it is not under consideration for publication elsewhere, and that if accepted it will not be published elsewhere in the same form, in English or in any other language, without the written consent of the publisher. The Editor welcomes submission by the authors of the names and addresses of up to four or five individuals who could expertly review the submitted manuscripts, and who are not from the same institutions as the authors. The Editor, of course, reserves the right to use these or other reviewers of his choice. It is understood that with submission of this article the authors have complied with the institutional policies governing the humane and ethical treatment of the experimental subjects, and that they are willing to share the original data and materials if so requested.

Electronic Submission All manuscripts must be submitted in English to *Toxicon*'s submission and review website <http://ees.elsevier.com/toxcon/>.

**Language:** English is the preferred language, but where submission of a manuscript in English is not possible, French, German or Spanish can be used as long as the paper is accompanied by a 200-300 word English abstract.

### Manuscript Preparation

**General:** Manuscripts must be typewritten in double-spaced form with wide margins. A font size of 12 or 10 pt is required. Avoid full justification, (i.e., do not use a constant right-hand margin.) Ensure that each new paragraph is clearly indicated. If possible, consult a recent issue of the

journal to become familiar with layout and conventions. The corresponding author should be identified (include a Fax number and E-mail address). Full postal addresses must be given for all co-authors. All numbers should be numbered consecutively. Authors should consult a recent issue of the journal for style if possible. An electronic copy of the paper should accompany the final version. The Editors reserve the right to adjust style to certain standards of uniformity. Authors should retain a copy of their manuscript since we cannot accept responsibility for damage or loss of papers. Original manuscripts are discarded one month after publication unless the Publisher is asked to return original material after use **Paper length:** *Toxicon* has set no standard length for papers, but the Editors insist upon a clear presentation of data in as concise a form as is consistent with good reporting. The fragmentation of a report into several short papers is discouraged.

**Abstracts:** There should be an abstract of no more than 200 words.

**Text:** Follow this order when typing manuscripts: Title, Authors, Affiliations, Abstract, Keywords, Main text (introduction, materials and methods, results and discussions), Acknowledgements, Appendix, References, Vitae, Figure Captions and then Tables. Do not import the Figures or Tables into your text. The corresponding author should be identified with an asterisk and footnote. All other footnotes (except for table footnotes) should be identified with superscript Arabic numbers.

**Units:** Units of measure must be clearly indicated **Symbols:** The Latin name must be given for all animal and plant species. Trade names or abbreviations of chemicals may be used only when preceded by the chemical or scientific name. Thereafter, trade names, common names or abbreviations should be used. **Mathematical equations:** Compound numbers should be in bold face Arabic numerals or underscored. **Conflict of interest :** *Toxicon* requires full disclosure of all potential conflicts of interest. All sources of funding supporting the work are to be declared. At the end of the manuscript text (and in the cover letter of the manuscript), under a subheading "Conflict of Interest statement", all authors must disclose any financial and personal relationships with other people or organisations that could inappropriately influence (bias) their work. If there are no conflicts of interest, the authors should state, "The authors declare that there are no conflicts of interest." Signed copies of the *Toxicon* Conflict of Interest policy form are required upon submission. The Conflict of Interest policy form can be downloaded [here](#). In order

to minimize delays, we strongly advise that the signed copies of these statements are prepared before you submit your manuscript. The corresponding author is responsible for sharing this document with all co-authors. Each and every co-author must sign an individual disclosure form. The corresponding author is responsible for uploading their form and those of their co-authors.

**References:** All publications cited in the text should be presented in a list of references following the text of the manuscript. In the text refer to the author's name (without initials) and year of publication (e.g. "Since Peterson (1993) has shown that?" or "This is in the agreement with results obtained later (Kramer, 1994)"). For three or more authors use the first author followed by "et al.", in the text. The list of references should be arranged alphabetically by authors' names. The manuscript should be carefully checked to ensure that the spelling of authors' names and dates are exactly the same in the text as in the reference list. References should be given in the following form: Mihelich, E.D., Carlson, D.G., Fox, N., Song, M., Schevitz, R.W., Snyder, D.W., 1997. Structure based design and therapeutic potential of phospholipase A<sub>2</sub> inhibitors. In: Uhl, W., Nevalainen, T.J., Buchler, M.W. (Eds.), Phospholipase A<sub>2</sub> Basic and Clinical Aspects in Inflammatory Disease, Karger, Basel, pp. 140-145. Possani, L.D., 1984. Structure of scorpion toxins. In: Tu, A.T.T. (Ed.), Handbook of natural toxins, vol. 2. Marcel Dekker, New York, pp. 513-550. Smith, L.A., 1998. Development of recombinant vaccines for botulinum neurotoxin. *Toxicon* 36 (11), 1539-1548.

**Illustrations:** All illustrations should be provided in camera-ready form, suitable for reproduction (which may include reduction) without retouching. Photographs, charts and diagrams are all to be referred to as "Figure(s)" and should be numbered consecutively in the order to which they are referred. They should accompany the manuscript, but should not be included within the text. All illustrations should be clearly marked on the back with the figure number and the author's name. All figures are to have a caption. Captions should be supplied on a separate sheet. *Line drawings:* Good quality printouts on white paper produced in black ink are required. All lettering, graph lines and points on graphs should be sufficiently large and bold to permit reproduction when the diagram has been reduced to a size suitable for inclusion in the journal. Dye-line prints or photocopies are not suitable for reproduction. Do not use any type of shading on computer-generated illustrations. *Photographs:* Original photographs must be supplied as they are to be reproduced (e.g. black and white or colour). If necessary, a scale

should be marked on the photograph. Please note that photocopies of photographs are not acceptable. Photographs must be kept to a minimum *Colour*: Where colour printing is required the author will be charged for colour printing at the current colour printing costs.

**Tables:** Tables should be numbered consecutively and given a suitable caption and each table typed on a separate sheet. Footnotes to tables should be typed below the table and should be referred to by superscript lowercase letters. No vertical rules should be used. Tables should not duplicate results presented elsewhere in the manuscript, (e.g. in graphs).

**Short Communications:** Short communications differ from full manuscripts only in that the research study does not lend itself to an extended presentation. Even though brief, the Short communication should represent a complete, coherent and self contained study. The quality of Short Communications is expected to be as good as that of full articles, and both full articles and Short communications will be refereed in an identical manner. The form is identical to that for a full article except that the report should not be divided into *Introduction, Materials and Methods, Results and Discussion*. An abstract of not more than 75 words should be provided. The Short Communication may not be longer than five double-spaced typewritten pages (not including references, tables and figures) and should include not more than two tables of two figures or one of each.

**Letters to the Editor:** These may be published if judged by the Editor to be of interest to the broad field of toxinology or of special significance to a smaller group of workers in a specialized field of toxinology. They should be headed 'Letter to the Editor' which should be followed by a title for the communication. Names of authors and affiliations should be at the end of the letter.

**Announcements:** *Toxicon* will only accept for publication announcements of great interest to toxinologists, such as notices of appropriate meetings and symposia and activities of the International Society of Toxinology.

**Reviews:** Articles of interest to toxinologists which are published in journals other than *Toxicon* may be abstracted in the Reviews section of *Toxicon*. Readers who feel that a particular article or book should be abstracted in this section are encouraged to bring their opinions to the attention of the Review Editor.

**Molecular Biology:** Papers on molecular biological aspects of toxins are welcome. They can include cloning, expression, genetic and related studies. The papers must add to the

understanding of the role or function of toxins. Papers providing cDNA sequences without any relevant conclusions are not acceptable. If cDNA sequences are included, authors must guarantee that the sequences will be deposited in a public gene bank before the publication of the paper in *Toxicon*.

**Clinical reports:** *Toxicon* will publish clinical reports on poisoning where a new therapeutic principle has been proposed or a decidedly superior clinical result has been established. Please observe the following guidelines:

1. The title and abstract should include the scientific as well as the local name for the species involved and should provide keywords for indexing systems, including the country where the envenoming or poisoning occurred and the principal or most important observation.
2. A brief description of the responsible organism and, ideally, a photographic record and details of its distinguishing features should be included. The specimen of the animal or plant should, if possible, be deposited in a recognized museum accessible to scientists from all over the world.
3. Clinicians caring for cases of envenoming and poisoning which seem likely to be of interest should save samples of blood, wound swab or aspirate, stomach contents and urine or, in fatal cases, a block tissue from the site of the bite or sting for subsequent immunodiagnosis.
4. Cases of bites by captive species have the advantage that the specimen has often been identified by the owner, but this identification is sometimes incorrect and in many cases, the precise geographical origin is uncertain. Independent verification is helpful. Some attempt should be made to investigate the effect of envenoming or poisoning on haematological, biochemical and other variables measurable in the laboratory.
5. The clinical description should document the evolution of symptoms, signs and results or investigations with references to time after bite/sting/ingestion.
6. The effect of treatment is of great interest and importance. Details of the manufacturer and specificity of antivenom should be given, and other drugs which may have modified the clinical presentation and natural history of envenoming or poisoning must be mentioned. The most valuable reports of therapeutic interventions and the only ones that

can be interpreted with confidence are those designed prospectively as randomized, double-blind, comparative or placebo- controlled trials, in which the numbers of patients chosen for each treatment group are justified by power calculations. In such cases the keywords 'randomized controlled trial' should be included for indexing purposes. Where possible, objective rather than subjective assessments of efficacy should be used.

7. Literature search has now been made easy by CD-ROM and other computerized systems in most countries. The available literature should be reviewed thoroughly so that repetition of previously published observations can be avoided and the new observations can be put in context.

Preparation of Supplementary Material Elsevier now accepts electronic supplementary material to support and enhance your scientific research. Supplementary files offer the author additional possibilities to publish supporting applications, movies, animation sequences, high-resolution images, background datasets, sound clips and more. Supplementary files supplied will be published online alongside the electronic version of your article in Elsevier web products, including ScienceDirect (☞ <http://www.sciencedirect.com/>). In order to ensure that your submitted material is directly usable, please ensure that data is provided in one of our recommended file formats. Files can be stored on diskette, ZIP-disk or CD (either MS-DOS or Macintosh). Authors should submit the material in electronic format together with the article and supply a concise and descriptive caption for each file. For more detailed instructions please visit ☞ <http://authors.elsevier.com/>.

ProofsProofs will be sent to the author (first named author if no corresponding author is identified of multi-authored papers) and should be returned within 48 hours of receipt. Corrections should be restricted to typesetting errors; any others may be charged to the author. Any queries should be answered in full. Please note that authors are urged to check their proofs carefully before return, since the inclusion of late corrections cannot be guaranteed. Proofs are to be returned by email or fax, or to the Log-in Department, Elsevier, Stover Court, Bampfylde Street, Exeter, Devon EX1 2AH, UK.

OffprintsAdditional offprints and copies of the issue can be ordered at a specially reduced rate using the order form sent to the corresponding author after the manuscript has been accepted.



US National Institutes of Health (NIH) voluntary posting ("Public Access") policy Elsevier facilitates author response to the NIH voluntary posting request (referred to as the NIH "Public Access Policy"; see <http://www.nih.gov/about/publicaccess/index.htm>) by posting the peer-reviewed author's manuscript directly to PubMed Central on request from the author, 12 months after formal publication. Upon notification from Elsevier of acceptance, we will ask you to confirm via e-mail (by e-mailing us at <mailto:NIHauthorrequest@elsevier.com>) that your work has received NIH funding and that you intend to respond to the NIH policy request, along with your NIH award number to facilitate processing. Upon such confirmation, Elsevier will submit to PubMed Central on your behalf a version of your manuscript that will include peer-review comments, for posting 12 months after formal publication. This will ensure that you will have responded fully to the NIH request policy. There will be no need for you to post your manuscript directly with PubMed Central, and any such posting is prohibited.

Copyright All authors must sign the "Transfer of Copyright" agreement before the article can be published. This transfer agreement enables Elsevier Ltd to protect the copyrighted material for the authors, without the author relinquishing his/her proprietary rights. The copyright transfer covers the exclusive rights to reproduce and distribute the article, including reprints, photographic reproductions, microfilm or any other reproductions of a similar nature, and translations. It also includes the right to adapt the article for use in conjunction with computer systems and programs, including reproduction or publication in machine-readable form and incorporation in retrieval systems. Authors are responsible for obtaining from the copyright holder permission to reproduce any material for which copyright already exists.

Author Services For queries relating to the general submission of manuscripts (including electronic text and artwork) and the status of accepted manuscripts, please contact Author Services, Log-in Department, Elsevier, The Boulevard, Langford Lane, Kidlington, Oxford OX5 1GB, UK. E-mail: [authors@elsevier.co.uk](mailto:authors@elsevier.co.uk), Fax: +44 (0) 1865 843905, Tel: +44 (0) 1865 843900. Authors can keep a track of the progress of their accepted article using <http://www.elsevier.com/trackarticle>

**Language Polishing:** Authors who require information about language editing and copyediting services pre-and post-submission please visit <http://www.elsevier.com/locate/languagepolishing%20or%20contact%20authorsupport@elsevier.com> for more information. Please note Elsevier neither endorses nor takes responsibility for

any products, goods or services offered by outside vendors through our services or in any advertising. For more information please refer to our [Terms & Conditions](#).

# Livros Grátis

( <http://www.livrosgratis.com.br> )

Milhares de Livros para Download:

[Baixar livros de Administração](#)

[Baixar livros de Agronomia](#)

[Baixar livros de Arquitetura](#)

[Baixar livros de Artes](#)

[Baixar livros de Astronomia](#)

[Baixar livros de Biologia Geral](#)

[Baixar livros de Ciência da Computação](#)

[Baixar livros de Ciência da Informação](#)

[Baixar livros de Ciência Política](#)

[Baixar livros de Ciências da Saúde](#)

[Baixar livros de Comunicação](#)

[Baixar livros do Conselho Nacional de Educação - CNE](#)

[Baixar livros de Defesa civil](#)

[Baixar livros de Direito](#)

[Baixar livros de Direitos humanos](#)

[Baixar livros de Economia](#)

[Baixar livros de Economia Doméstica](#)

[Baixar livros de Educação](#)

[Baixar livros de Educação - Trânsito](#)

[Baixar livros de Educação Física](#)

[Baixar livros de Engenharia Aeroespacial](#)

[Baixar livros de Farmácia](#)

[Baixar livros de Filosofia](#)

[Baixar livros de Física](#)

[Baixar livros de Geociências](#)

[Baixar livros de Geografia](#)

[Baixar livros de História](#)

[Baixar livros de Línguas](#)

[Baixar livros de Literatura](#)  
[Baixar livros de Literatura de Cordel](#)  
[Baixar livros de Literatura Infantil](#)  
[Baixar livros de Matemática](#)  
[Baixar livros de Medicina](#)  
[Baixar livros de Medicina Veterinária](#)  
[Baixar livros de Meio Ambiente](#)  
[Baixar livros de Meteorologia](#)  
[Baixar Monografias e TCC](#)  
[Baixar livros Multidisciplinar](#)  
[Baixar livros de Música](#)  
[Baixar livros de Psicologia](#)  
[Baixar livros de Química](#)  
[Baixar livros de Saúde Coletiva](#)  
[Baixar livros de Serviço Social](#)  
[Baixar livros de Sociologia](#)  
[Baixar livros de Teologia](#)  
[Baixar livros de Trabalho](#)  
[Baixar livros de Turismo](#)